· Original article ·

# Fundus features of high myopia in young adults: a threeyear follow-up

Li–Li Liu<sup>1</sup>, Wei–Feng Liu<sup>2</sup>

Foundation item: Nanchang Science and Technology Support Program (No. 2012–37–7)

<sup>1</sup>Department of Ophthalmology, The Eye Hospital of Nanchang University, Nanchang 330008, Jiangxi Province, China

<sup>2</sup>Department of Ophthalmology, Third Affiliated Hospital of Nanchang University, Nanchang 330008, Jiangxi Province, China

**Correspondence to:** Wei – Feng Liu. Department of Ophthalmology, Third Affiliated Hospital of Nanchang University, Nanchang 330008, Jiangxi Province, China. 18970040725@163.com

Received:2017-02-09 Accepted:2017-03-31

# 中青年高度近视患者三年眼底形态特征变化 研究

刘莉莉1. 刘维锋2

基金项目:南昌市科技支撑计划(No. 2012-37-7)

(作者单位:<sup>1</sup>330008 江西省南昌市南昌大学附属眼科医院;<sup>2</sup>330008 江西省南昌市南昌大学第三附属医院眼科医院)

作者简介:刘莉莉,广州暨南大学研究生毕业,副主任医师,研究 方向:眼底病。

通讯作者:刘维锋,重庆医科大学研究生毕业,副主任医师,研究 方向:眼底病。18970040725@163.com

### 摘要

**目的:**评估中青年高度近视眼近视弧和视网膜形态的 3a 变化。

方法:回顾性研究。收集 22 例 32 眼 35~45 岁过-9.00D 的 高度近视眼,对比 3a 前、3a 后视盘、近视弧、脉络膜萎缩 弧、近视弧种类、平均视网膜厚度和视网膜总体积的变化。 结果:经统计 3 年前、后视盘面积变化差异无统计学意义 (t=0.95, P=0.35); 3 年后近视弧和脉络膜萎缩弧面积 分别增加 0.69±0.71mm<sup>2</sup>、0.57±0.97mm<sup>2</sup>,差异有统计学 意义(t=-3.99, P=0.001;t=-2.33, P=0.03)。3 年前、 后近视弧种类、平均视网膜厚度和视网膜总体积变化差异 无统计学意义(P>0.05)。

结论:大于-9.00DS的中青年高度近视患者三年主要改变 指标是近视弧和脉络膜萎缩弧面积的增加,可作为临床随 诊监测的形态学指标。

关键词:近视弧;脉络膜萎缩弧;高度近视

引用:刘莉莉,刘维锋.中青年高度近视患者三年眼底形态特征变化研究.国际眼科杂志2017;17(5):825-828

## Abstract

• AIM: To evaluate changes in peripapillary atrophy (PPA) and retinal in young adults with high myopia (HM) for three years.

• METHODS:A total of 22 HM patients (*n*=32 eyes, >-9 D), 35-45y, were enrolled in this self-controlled retrospective review. The following parameters were measured at baseline and 3-year follow-up visits: area of optic nerve head (ONH); area of peripapillary atrophy (PPA); area of peripapillary chorioretinal atrophy (PCA); type of PPA; average retinal thickness (ART); and total central retinal volume (TCRV).

• RESULTS: There were no changes in the area of ONH (t=0.95, P=0.35) between baseline and 3-year follow-up visits. In contrast, the areas of PPA and PCA were significantly greater  $(0.69 \pm 0.71 \text{ and } 0.57 \pm 0.97 \text{ mm}^2$ , respectively) at the 3-year follow-up versus baseline (t=-3.99, P=0.001 and t=-2.33, P=0.03, respectively) visits. There were no changes in the type of the PPA. ART and TCRV did not differ significantly at the 3-year follow-up versus baseline visits (P>0.05).

• CONCLUSION: Increased areas of PCA and PPA are the main fundus features of HM (>-9 D) in young adults. PPA and PCA should be important morphological parameters during follow-up for HM in clinic.

• KEYWORDS: peripapillary atrophy, peripapillary chorioretinal atrophy, high myopia

DOI:10.3980/j.issn.1672-5123.2017.5.06

**Citation**: Liu LL, Liu WF. Fundus features of high myopia in young adults: a three-year follow-up. *Guoji Yanke Zazhi (Int Eye Sci)* 2017;17(5):825-828

# INTRODUCTION

Age contributes considerably to the progression of high myopia  $(HM)^{[1]}$ . A number of 30-year follow-up studies of persons <40y-of-age with congenital HM reported preservation of good visual acuity  $(VA)^{[2-3]}$ , while studies of HM persons >40y-of-age have reported generally poor  $VA^{[4-5]}$ . Such findings suggest that 40y-of-age represents a transformative stage, with formation of myopic maculopathy that compromises VA. Therefore, 35-45y represents an important stage in the progression of HM.

Myopic maculopathy is the most common complication of HM. Research shows that 88. 9% - 96.3% of the VA of persons with myopic maculopathy decreases to <20/200 within a 5-10y period<sup>[6]</sup>. Peripapillary chorioretinal atrophy (PCA) and

peripapillary atrophy (PPA) are seen frequently in HM eyes<sup>[1,7-8]</sup>. In fact, PPA may be regarded as a prognosticator of development of pathological myopia in later life<sup>[9]</sup>. An important question is that of how PCA and PPA change in HM in young adults. Which parameters to observe and how long do we follow-up for these case in clinic. To answer this, the present study was designed to evaluate fundus characteristics of HM eyes (> -9 D) in persons 35-45y of age at baseline and 3-year follow-up visits.

# SUBJECTS AND METHODS

A total of 22 patients (n=32 eyes) with HM were enrolled in this study, which was conducted from May 2008 to August 2013. There were 17 women (n=23 eyes) and five men (n=9 eyes). Ages ranged from 35 to 45y (mean, 39.76±5.32y). Spherical equivalents (SEs) ranged from -9 to -18D (mean, -16.46 D). Inclusion criteria comprised having well-defined macular optical coherence tomographic (OCT) images. Exclusion criteria comprised evidence of any retinal pathology other than myopia or systemic diseases, as evaluated at the baseline visit. Follow – up times ranged from 35 to 63 mo (mean, 44.29±11.61mo).

Axial lengths (ALs) were measured five times in each eye using an IOL Master (Carl Zeiss Meditec). The mean of ALs was calculated.

Fundus images were captured using a 3D - OCT (Topcon Meditec, Tokyo, Japan). The foveola was located and centered. The scan area was  $6 \times 6$  mm. Parameters of the scan area included average 1 - mm central retinal thickness (CRT); average 2.5mm paracentral retinal thickness (PRT) in four sectors, including nasal, superior, temporal, and inferior in the second ring plus the third ring; and total 6mm central retinal volume (TCRV) (Figure 1).

Areas of the various parameters were automatically analyzed by the 3D-OCT 2000 clinical autoanalyzer module. Parameters (Figure 2) included area of optic nerve head (ONH); total area of peripapillary atrophy (T-PPA); area of peripapillary atrophy (PPA) area, *i. e.*, T-PPA minus ONH area; area of peripapillary chorioretinal atrophy (PCA).

The PPA typeswere peripapillary halo (PH) and peripapillary crescent (PC). The PPA encompassing the circumference of the ONH was classified as PH; the rest of PPA was classified as PC.

The parameters were a normal distribution. A paired-sample t-test was performed using version 13. 0 SPSS software, (SPSS, Chicago, IL, USA). A two-sided *P*-value of <0.05 was considered statistically significant.

#### RESULTS

A total of 32 HM eyes had uncorrected VA (UCVA) of  $1.32 \pm 0.42$  LogMAR units, Best-corrected VA (BCVA) ranged from 0 to 0.7 logMAR (mean,  $0.17 \pm 0.18$  logMAR).

There were no changes in BCVA, SE, ONH from baseline to 3-year follow-up visits (all *P*>0.05). There were significant difference for increase in AL PPA and PCA at the 3-year visit

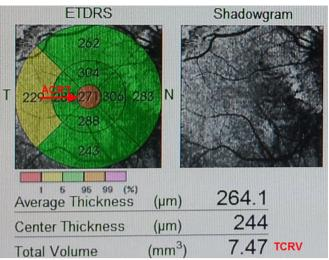

Figure 1 Average 1 mm center retina thickness (ACRT), average 2.5 mm sector (the second ring plus the third ring) in the nasal, superior, temple, inferior retina thickness (ART), and total 6 mm center retina volume (TCRV).

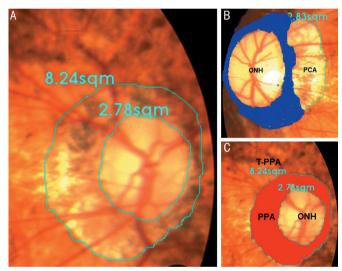

**Figure 2** Fundus of HM A: PPA of HM; B: Area of the total peripapillary atrophy (T – PPA); Area of the optic nerve head (ONH); Area of peripapillary atrophy (PPA=T–PPA minus ONH; red area); C: Area of the peripapillary chorioretinal.

compare to baseline (t = -3.31, P = 0.021; t = -3.99, P = 0.001; t = -2.33, P = 0.03, respectively) (Table 1) The type of the PPA varied: 15 (47%) eyes had PC and 17 (53%) eyes had PH at baseline. Seventeen PH eyes didn't progress into PC at the 3-year follow-up visit. Morphological changes of the retina included no significant differences in 1-mm ACRT, quarterly average retinal thickness (RT), or TCRV between baseline and 3 - year follow - up (all P > 0.05) (Table 2).

#### DISCUSSION

The clinical characteristics of HM patients include PPA, tilting of the ONH, staphyloma and myopic maculopathy. Recent studies have shown PPA to be one of the early signs of myopia, appearing earlier than do macular changes<sup>[9-10]</sup>. PPA

Int Eye Sci, Vol. 17, No. 5, May 2017 http://ies.ijo.cn Tel:029-82245172 85263940 Email: IJO. 2000@163. com

Table 1 The parameter	$x \pm s$				
Parameters	Baseline	After three years	Difference value	t	Р
BCVA (logMAR)	0.17±0.18	0.17±0.19	$0.00 \pm 0.07$	-0.16	0.86
SE (D)	$-16.46 \pm 0.57$	-17.00±1.56	$0.58 \pm 1.23$	0.81	0.49
AL (mm)	29.08±0.94	29.43±1.19	$-0.34\pm0.25$	-3.31	0.021
ONH area (mm <sup>2</sup> )	2.88±0.89	$2.81\pm0.78$	$0.06 \pm 0.28$	0.95	0.35
PPA area $(mm^2)$	$5.47 \pm 3.20$	6.16±3.77	$-0.69\pm0.71$	-3.99	0.001
PCA area (mm <sup>2</sup> )	$1.76 \pm 2.02$	$2.33\pm 2.51$	$-0.57\pm0.97$	-2.33	0.034

Table 2 Morphological of retina between baseline and after three years

Table 2       Morphological of ret	$\bar{x}\pm s$				
Parameters	Baseline	After three years	Difference value	t	Р
1 mm ACRT (um)	243.26±53.90	257.93±31.46	-14.66±48.31	-1.17	0.25
nasal sector ART (um)	286.26±22.20	$280.56 \pm 26.34$	$5.70\pm20.28$	1.08	0.29
inferior sector ART (um)	284.13±63.95	285.10±85.69	$-0.96 \pm 37.78$	-0.09	0.92
temple sector ART (um)	271.00±42.62	$262.46 \pm 45.85$	8.53±15.38	2.14	0.05
superior sector ART (um)	276.06±13.02	271.40±13.39	4.66±17.29	1.04	0.31
TCRV (mm <sup>3</sup> )	$7.72 \pm 0.92$	7.64±1.19	$0.08 \pm 0.56$	0.49	0.63

is an important and easily observable prognosticator for progression to HM.

The age at which HM shows no progression has been reported to be  $30.9 \pm 15.6 y^{[10]}$  and that for progression of maculopathy, 38.3 ± 16.  $2y^{[11]}$ . Liu *et al*<sup>[12]</sup> concluded that 48y of age is when HM maculopathy occurs. This show that the age of progression of HM maybe occur from 38 to 48y. This stage is important period to observe in clinic for HM cases. Accordingly, 35-45y of age of HM enrolled this study.

No changes in thearea of the ONH and increase in the area of PPA and PCA for 3-year follow-up. This showed PPA and PCA maybe a prognostic indicator of progression in HM. But there were no changes in retinal macular thickness. This finding further supports the theory that only a small area continues to escalate in area between the temporal margin of the ONH and the fovea<sup>[13-14]</sup>.

Longer AL with greater PPA at the three-year follow-up visit versus baseline see Table 1. The same state as Nonaka et  $al^{[15]}$  In the present study, no change in PPA type. The mean age of HM persons with PH was 10y greater than those with PC, but the difference in mean AL between the two groups was only 0.2 mm and is, therefore, not statistically significant<sup>[15]</sup>. This means that PPA type is not associated with AL, but is associated with age.

In our clinic, posterior staphyloma is another morphological characteristic that is considered to be an important sign of the progression of HM. There was no change in BCVAs at the 3y follow-up compared with baseline. VA is associated with maculopathy and decreases slowly<sup>[10,12]</sup>. VA is a very important sign when monitoring HM maculopathy. The relationships among the PPA, posterior staphyloma, and VA should continue to be observed.

In summary, there were no changes in BCVA, SE, area of ONH, average RT, or TCRV from baseline to 3-year followup visits, while AL, PCA, and PPA increased. In total, these were the main fundus characteristics for -9DS young HM adults at the 44-month follow-up visit. PPA and PCA should be important morphological parameters during followup for HM in clinic.

### REFERENCES

1 Kobayashi K, Ohno-Matsui K, Kojima A, Shimada N, Yasuzumi K, Yoshida T, Futagami S, Tokoro T, Mochizuki M. Fundus characteristics of high myopia in children. Jpn J Ophthalmol 2005;49(4):306-311

2 Nagaoka N, Ohno - Matsui K, Saka N, Tokoro T, Mochizuki M. Clinical characteristics of patients with congenital high myopia. Jpn J Ophthalmol 2011;55(1):7-10

3 Yoshida T, Ohno-Matsui K, Ohtake Y, Takashima T, Futagami S, Baba T, Yasuzumi K, Tokoro T, Mochizuki M. Long - term visual prognosis of choroidal neovascularization in high myopia: a comparison between age groups. Ophthalmology 2002;109(4):712-719

4 Hsiang HW, Ohno-Matsui K, Shimada N, Hayashi K, Moriyama M, Yoshida T, Tokoro T, Mochizuki M. Clinical characteristics of posterior staphyloma in eyes with pathologic myopia. Am J Ophthalmol 2008;146 (1):102-110

5 Tabandeh H, Flynn HW Jr, Scott IU, Lewis ML, Rosenfeld PJ, Rodriguez F, Rodriguez A, Singerman LJ, Schiffman J. Visual acuity outcomes of patients 50 years of age and older with high myopia and untreated choroidal neovascularization. Ophthalmology 1999; 106(11): 2063-2067

6 Yoshida T, Ohno-Matsui K, Yasuzumi K, Kojima A, Shimada N, Futagami S, Tokoro T, Mochizuki M. Myopic choroidal neovascularization: a 10-year follow-up. Ophthalmology 2003;110(7): 1297-305

7 Ramrattan RS, Wolfs RC, Jonas JB, Hofman A, de Jong PT. Determinants of optic disc characteristics in a general population: The Rotterdam Study. Ophthalmology 1999;106(8):1588-1596

8 Xu L, Li Y, Wang S, Wang Y, Wang Y, Jonas JB. Characteristics of highly myopic eyes: the Beijing Eye Study. Ophthalmology 2007; 114 (1):121-126

9 Samarawickrama C, Mitchell P, Tong L, Gazzard G, Lim L, Wong TY, Saw SM. Myopia - related optic disc and retinal changes in adolescent

# 国际眼科杂志 2017 年 5 月 第 17 卷 第 5 期 http://ies.ijo.cn 电话:029-82245172 85263940 电子信箱:JJO.2000@163.com

children from singapore. *Ophthalmology* 2011;118(10):2050-2057 10 Hayashi K, Ohno-Matsui K, Shimada N, Moriyama M, Kojima A, Hayashi W, Yasuzumi K, Nagaoka N, Saka N, Yoshida T, Tokoro T, Mochizuki M. Long-term pattern of progression of myopic maculopathy: a natural history study. *Ophthalmology* 2010;117(8):1595-1611

11 Shih YF, Ho TC, Hsiao CK, Lin LL. Visual outcomes for high myopic patients with or without myopic maculopathy: a 10 year follow up study. *Br J Ophthalmol* 2006;90(5):546-550

12 Liu WF, Shi AN, Zeng Y, Jin Y, Wang SS, Shi X. To study the correlation of peripapillary crescent shape and fundus disease of myopia

in high myopia. Rec Adv Ophthalmol 2011;31:37-40

13 Chui TY, Zhong Z, Burns SA. The relationship between peripapillary crescent and axial length: Implications for differential eye growth. *Vision Res* 2011;51(19):2132-2138

14 Nakazawa M, Kurotaki J, Ruike H. Longterm findings in peripapillary crescent formation in eyes with mild or moderate myopia. *Acta Ophthalmol* 2008;86(6):626-629

15 Nonaka A, Hangai M, Akagi T, Mori S, Nukada M, Nakano N, Yoshimura N. Biometric features of peripapillary atrophy beta in eyes with high myopia. *Invest Ophthalmol Vis Sci* 2011;52(9):6706-6713

# 热烈祝贺《国际眼科杂志(中文刊)》被世界著名 检索系统 DOAJ 收录

本刊讯 本刊编辑部于 2017 年 1 月 24 日收到 The DOAJ Team 的邮件,正式通知 Guoji Yanke Zazhi《国际 眼科杂志》已被 DOAJ 重新收录。

DOAJ(Directory of Open Access Journals)为全球最具影响力的开放存取期刊数据库之一,由瑞典 Lund 大学图书馆创建和维护。该系统收录期刊的文章都是经过同行评议或严格评审的,质量高并与期刊同步,都能免费下载全文,是做研究的好帮手。DOAJ的优势在于收录的期刊有着严格的质量控制,包括很多 SCI 期刊。 DOAJ 收录的 OA 期刊数量非常多,属于目前最好的 OA 期刊目录网站。目前 DOAJ 已收录全世界 129 个国家的 9512 种期刊,据中国高校科技期刊研究会国际检索系统咨询部 2014 年 10 月统计,被 DOAJ 收录的中国期 刊为 66 种,约占中国科技期刊的 1%,其中包括《国际眼科杂志(中文刊)》International Eye Science(IES)和英文刊 International Journal of Ophthalmology(IJO)。

《国际眼科杂志》英文刊 IJO 和中文刊 IES 先后被 DOAJ 收录为本刊国际化发展取得的又一可喜成果,它将进一步提高本刊的国际显示度和影响力,并将为促进本刊国际化发展发挥重要作用。

《国际眼科杂志》编辑部