## Prevalence of ocular demodicosis among patients at Tertiary Care Center, Bangkok, Thailand

Ngamjit Kasetsuwan<sup>1</sup>, Kitchaporn Kositphipat<sup>1</sup>, Mathu Busayarat<sup>1</sup>, Pawanrat Threekhan<sup>2</sup>, Kanok Preativatanyou<sup>3</sup>, Atchara Phumee<sup>2</sup>, Padet Siriyasatien<sup>3,4</sup>

<sup>1</sup>Department of Ophthalmology, Faculty of Medicine, Chulalongkorn University, Bangkok 10330, Thailand

<sup>2</sup>National Institute of Health, Department of Medical Sciences, Ministry of Public Health, Nonthaburi 11000, Thailand

<sup>3</sup>Department of Parasitology, Faculty of Medicine, Chulalongkorn University, Bangkok 10330, Thailand

<sup>4</sup>Excellence Center for Emerging Infectious Disease, King Chulalongkorn Memorial Hospital, Thai Red Cross Society, Bangkok 10330, Thailand

**Correspondence to:** Padet Siriyasatien. Department of Parasitology, Faculty of Medicine, Chulalongkorn University, Bangkok 10330, Thailand. padet.s@chula.ac.th

Received: 2016-07-27 Accepted: 2016-10-13

#### Abstract

 AIM: To determine the prevalence of ocular demodicosis by both microscopic examination and molecular detection among patients at King Chulalongkorn Memorial Hospital, Thai Red Cross Society, Bangkok.

• METHODS: One hundred individuals were enrolled in the study and were divided into five age groups. The meibomian gland dysfunction (MGD) score and qualities of cylindrical dandruff (CD) were also determined. *Demodex* mite infestations of eyelash samples were screened by both microscopic examination and semi-nested polymerase chain reaction (PCR).

• RESULTS: The prevalence of ocular demodicosis as determined by microscopic examination was 42% [*Demodex* folliculorum (*D. folliculorum*) 41% and *Demodex brevis* (*D. brevis*) 1%]. Among patients who had ocular *Demodex* infestation, 69% have CD and had an average MGD score of 4; in patients without demodicosis, 15.5% had CD and had an average MGD score of 4.12. Prevalence of ocular demodicosis as determined by semi-nested PCR was 79% (*D. folliculorum* 78% and *D. brevis* 1%).

• CONCLUSION: This is the first report on the prevalence of ocular demodicosis in Thailand. Patients with CD also had *Demodex* mites present. Semi-nested PCR is better than microscopy for *Demodex* infestation detection. An extensive survey with more representative samples is required to determine the prevalence in the country. • **KEYWORDS:** prevalence; ocular demodicosis; *Demodex folliculorum; Demodex brevis*; Thailand **DOI:10.18240/ijo.2017.01.20** 

Kasetsuwan N, Kositphipat K, Busayarat M, Threekhan P, Preativatanyou K, Phumee A, Siriyasatien P. Prevalence of ocular demodicosis among patients at Tertiary Care Center, Bangkok, Thailand. *Int J Ophthalmol* 2017;10(1):122-127

#### INTRODUCTION

The word *Demodex* is of Greek origin, demos means wax or fat, and dex means insect<sup>[1]</sup>. *Demodex* mites are elongated ectoparasites found on human body surfaces, such as the face, cheeks, forehead, nose, or eyelids<sup>[2]</sup>. The parasites are classified in the class Arachnida, superorder Acariforme. Several species of *Demodex* have been described, but only *Demodex folliculorum* (*D. folliculorum*) and *Demodex brevis* (*D. brevis*) are claimed to be etiologic pathogens of human demodicosis<sup>[3]</sup>. *D. folliculorum* is approximately 0.35-0.4 mm long and is commonly found in the infundibular part of lash follicles, whereas *D. brevis* is approximately 0.15-0.2 mm long and live deeper in lash sebaceous glands and meibomian glands<sup>[4]</sup>.

Clinical manifestations of ocular *Demodex* infestation vary from asymptomatic to cylindrical dandruff (CD), eyelash disorders, lid margin inflammation, meibomian gland dysfunction (MGD), blepharoconjunctivitis, blepharokeratitis or even rare reported cases of vesiculopustular rash<sup>[5]</sup>. Previous studies reported that the prevalence of *Demodex* eyelash infestation was higher in lashes with CD<sup>[4]</sup>. Türk *et al*<sup>[6]</sup> and Zhao *et al*<sup>[7]</sup> stated that the incidence of *Demodex* infestation was high in patients with blepharitis. Moreover, Liang *et al*<sup>[8]</sup> reported a higher prevalence of *D. brevis* in chalazion patients by using lash sampling and microscopic counting methods. However, the prevalence of eyelash demodicosis in a population varies from 20.0%-90.0%<sup>[3,7,9]</sup>.

*Demodex* mites can be detected by a skin scraping examination, standard skin surface biopsy, commedo-extraction, or adhesive tape, cellophane tape, and squeezing methods<sup>[10]</sup>, while ocular demodicosis can be determined by eyelash removal. Detection of *Demodex* mites and differentiation between D. folliculorum and D. brevis can be performed using microscopic examinations based on their morphological characteristics. However, microscopic examination for the detection and identification of Demodex mites has difficulties, especially in the immature stages of the Demodex mites. Several reports described using molecular techniques for detection of Demodex mites, such as polymerase chain reaction (PCR) that targets several genes for the detection and identification of Demodex mites<sup>[11-14]</sup>. For example, Zhao et al<sup>[14]</sup> revealed that PCR of the mitochondrial 16S ribosomal DNA (16SrDNA) and sequencing analysis has been developed to identify Demodex spp.

Prevalence of ocular demodicosis in Thailand has never been fully evaluated; therefore, the aim of this study is to determine the prevalence of *Demodex* infestation in eyelashes among Thai patients in different age groups who visited the Outpatient Department at King Chulalongkorn Memorial Hospital. Moreover, we compared the prevalence of ocular demodicosis between microscopic examination and semi-nested PCR methods. Data obtained from the study provide fundamental data regarding the prevalence of ocular *Demodex* infestation and identification of the human Demodex mite species in Thailand.

## MATERIALS AND METHODS

Subjects The study was ethically approved by the Institutional Review Board of the Faculty of Medicine, Chulalongkorn University, Bangkok, Thailand (IRB 073/56). Patients were informed, and the consent was obtained from all patients. One hundred patients were included in this study. The patients were categorized into five age groups (20 patients per each group; the age groups were divided as follows: 0-20, 21-40, 41-60, 61-80 and >80y). All patients were randomly selected from the Outpatient Department at King Chulalongkorn Memorial Hospital from January to August 2012. Then, routine complete eye examinations, including the examination of eyelids, were performed. The MGD score (0-10; normal =0, mild =0.1-3.3, moderate =3.4-6.6, severe =6.7-10) was evaluated. CD was defined as scales that form clear cuffs collaring the lash root; CD was distinguished from greasy scales that do not rest on the root of the lash and are identified in Figure 1.

Eyelash Sampling and Microscopic Detection of Demodex **spp.** Eyelash sampling was performed for each case; lashes with CD were considered (Figure 2A) under examination by slit-lamp microscopy (Model SL-D7; Topcon, Tokyo, Japan) at a magnification of 16×. Eight lashes were removed from each case by fine forceps, four from the left eye and four from the right eye. For each eye, two lashes were removed from the upper lid, and two were removed from the lower lid; a lash from each of the upper and lower lids was placed separately on a glass slide. The coverslip was mounted onto each lash before slowly pipetting a drop of normal saline solution to the edge of the coverslip; each slide was examined under a microscope at 10× and 40× magnifications (Figure 2B). All slides were sent

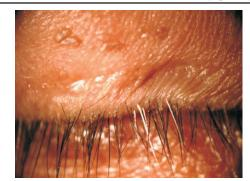

Figure 1 Characteristic of CD.

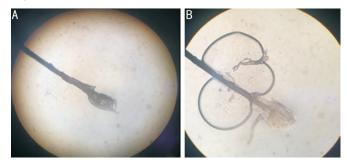

Figure 2 An eyelash with CD on dry slide (A) and an eyelash with CD in normal saline (B).

to the Department of Parasitology, Faculty of Medicine, Chulalongkorn University for further semi-nested PCR analysis.

## Molecular Detection of Demodex spp.

**DNA extraction** Eye lash samples (from both upper and lower lids) were transferred into 1.5 mL microcentrifuge tubes containing 100 µL of lysis buffer. Samples were then processed for total DNA extraction by a tissue DNA extraction kit (Invisorb® Spin Tissue Mini Kit, Invitek, Germany) according to the manufacturer's instructions. DNA was eluted in 50 mL of elution buffer; quantity and quality was determined by a Nanodrop 2000c apparatus (Thermo Scientific, USA). The extracted DNA samples were kept at -80°C for long-term storage.

Primer design Primers were designed based on the 18S ribosomal RNA (18SrRNA) gene of Demodex mites. The gene sequences of D. folliculorum (accession no JF783994 and JF783996) and D. brevis (accession no JF783998, JF783999, and HQ844220) were obtained from the GenBank database. Three primers were used in this study: the forward primer Dm2F-(5'-TAACAGGTGACGGGGAATC-3') and the reverse primer Dmm2R-(5'-TAGTGGTTGACCCAATAACA-3') were used for detection of D. folliculorum with expected PCR products with a size of 382 bp; the reverse primer DDm2R-(5'-AACA-CYCGGTAAAGAGC-3') was used for detection of D. brevis with expected PCR products with a size of 317 bp. The primers were synthesized by 1st BASE Oligonucleotide Synthesis Services (1<sup>st</sup> BASE Laboratories, Malaysia).

Semi-nested polymerase chain reaction amplification The PCR reaction was composed of 9.3  $\mu L$  of double distilled water, 2.5 µL of 10×Taq buffer, 2 mmol/L of dNTPs, 25 mmol/L of MgCl<sub>2</sub>, 1 µL of each primer, and 1 unit of Taq DNA poly-

#### Prevalence of ocular demodicosis in Bangkok, Thailand

merase (Fermentas, USA). Thermal cycle conditions were initial denaturation for 5min at 95 °C , followed by 35 cycles of denaturation at 95 °C for 30s, annealing at 54.7 °C for 1s, extension at 72 °C for 1min and the final extension at 72 °C for 5min. The PCR products were detected on a 1.5% agarose gel stained with 0.5  $\mu$ g/mL of ethidium bromide and were visualized with Quantity One Quantification Analysis Software version 4.5.2 (Gel Doc EQ System; Bio-Rad, CA, USA).

**DNA cloning and sequencing** To confirm that PCR products were amplified from the *Demodex* gene, PCR products obtained from semi-nested PCR were ligated into a pGEM-T Easy Vector (Promega, USA). The ligations were then used to transform *Escherichia coli* DH5 $\alpha$  strain competent cells. The recombinant DNA was screened using the blue-white colonies system. The colonies containing the inserted gene were cultured, and the purified plasmid DNA was extracted by using the Invisorb<sup>®</sup> Spin Plasmid Mini kit (STRATEC molecular GmbH, Germany) according to the manufacturer's instructions. The purified plasmids were sequenced by 1<sup>st</sup> Base laboratories in Malaysia.

**Statistical Analysis** The prevalence of *Demodex* was recorded for each age group in both microscopic and PCR techniques. The correlation between *Demodex* and the non-*Demodex* group was analyzed as a percentage.

#### RESULTS

One hundred individuals were enrolled in the study that included 34 males and 66 females. The mean age was 48y (ranging from 6-87 years old). The incidence of ocular *Demodex* infestation determined by microscopic examination in this study was 42%. The prevalence of each age group was 25% (5 cases), 15% (3 cases), 40% (8 cases), 60% (12 cases), and as much as 70% (14 cases) in the 0-20, 21-40, 41-60, 61-80, and >80 years age groups, respectively (Table 1). Among the subjects who had *Demodex*, 69% also had CD; in subjects who did not have *Demodex*, CD was found in only 15.5% (Table 2). In individuals with *Demodex*, the MGD score was 4.0 (range 0-10); in individuals without *Demodex*, the MGD score was 4.12 (range 0-10) (Table 2). The prevalence of *D. folliculorum* and *D. brevis* from microscopic examination was 41% and 1%, respectively (Table 3).

Semi-nested PCR was performed with total DNA extracted from 100 eye lash samples. PCR was able to amplify the 18SrRNA gene from both human *Demodex* mite species with approximately 382 bp for *D. folliculorum* and 317 bp for *D. brevis* (Figure 3). Amplified sequences of *D. folliculorum* and *D. brevis* were submitted to GenBank and were assigned to accession numbers KT449878 and KT449882, respectively. Nucleotide sequences of both *Demodex* species compared with the Gen-Bank database revealed that the percentage of *D. folliculorum* and *D. brevis* is approximately 99.04% and 100%, respectively. In the semi-nested PCR techniques, *D. folliculorum* can be detected more easily than in microscopic examination, but

Table 1 Prevalence of Demodex categorized in age group							
Age (a)	No. of	Individuals with	Ocular demodicosis				
	cases	Demodex	(%)				
0-20	20	5	25				
21-40	20	3	15				
41-60	20	8	40				
61-80	20	12	60				
>80	20	14	70				
Total	100	42	42				

Table 2 Percentage of cases with CD and average MGD score inindividual with and without Demodex determined by microscopicexaminationn (%)

No. of case	Average MGD
with CD	score
29 (69)	4.0
9 (15.5)	4.12
	with CD 29 (69)

CD: Cylindrical dandruff; MGD: Meibomian gland dysfunction.

Table 3 Prevalence of ocular demodicosis determined by microscopicexamination and semi-nested PCR%

Parameters	Prevalence		
Microscopic examination			
D. folliculorum	41		
<i>D. brevis</i> Semi-nested PCR	1		
D. folliculorum	78		
D. brevis	1		

PCR: Polymerase chain reaction.

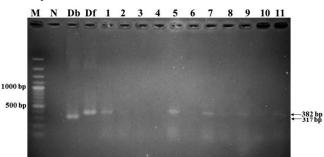

**Figure 3 A 1.5% gel electrophoresis showed PCR products amplified by semi-nested PCR** Lane 1:100 bp DNA standard marker; Lane N: Negative control; Lane Db: Positive control (*D. brevis*); Lane Df: Positive control (*D. folliculorum*); Lane 1-11: Eyelash samples.

*D. brevis* showed the same result with both techniques. The prevalence of *D. folliculorum* was 78%, while the prevalence of *D. brevis* was 1% when determined by semi-nested PCR (Table 3). All individuals who had CD (38 cases) were positive for *Demodex* mites when analyzed with semi-nested PCR; some of these patients did not have CD. In individuals with *Demodex* determined by semi-nested PCR, the MGD score was 4.04, whereas in individuals without *Demodex*, the MGD score was 4.02 (Table 4).

#### DISCUSSION

*Demodex* mites are widespread parasites that live on hair follicles and in the pilosebaceous gland of the eyelids. Several studies reported that ocular demodicosis is associated with conditions such as blepharitis<sup>[6]</sup>, rosacea<sup>[15]</sup>, oily skin surface<sup>[16]</sup>,

Table 4 Percentage of cases with CD and average MGD score inindividual with and without Demodex determined by semi-nestedPCRn (%)

Semi-nested PCR	No. of case with CD	Average MGD score
Individual with Demodex (79)	38 (48.1)	4.04
Individual without Demodex (21)	0 (0)	4.02

PCR: Polymerase chain reaction; CD: Cylindrical dandruff; MGD: Meibomian gland dysfunction.

uncontrolled blood sugar in diabetic patients<sup>[17]</sup>, pregnant with gestational diabetes<sup>[18]</sup>, malignancy, malnutrition and children with a low socioeconomic status<sup>[19]</sup>. Most studies have focused on skin demodicosis; few have studied the prevalence of *Demodex* in eyelashes of the general population.

Wesolowska et al<sup>[9]</sup> studied 290 individuals who were divided into groups (inpatients, drug abusers, health professionals, medical students) and reported that the overall prevalence was 41%. They found that the 70-79 years old drug abuser group had the highest prevalence rate of 75%; this group may be prone to HIV infection, but the prevalence was not significantly higher than other groups. In contrast with previous studies, some suggested that the prevalence of demodicosis was higher in immunocompromised hosts, such as those with diabetes, pregnancy, leukemia and human immunodeficiency virus (HIV)<sup>[18,20-22]</sup>. Another study suggested that immunosuppression did not seem to increase the rate of *Demodex* spp. infection<sup>[23]</sup>. One reason that could explain this discrepancy is that they might not be susceptible to infection if the immune system was not very deficient; additionally, in the era of anti-retroviral therapy, the prevalence may increase in severely immunocompromised hosts.

The average prevalence of eyelash *Demodex* infestation that was determined by microscopic examination in this study was 42%. The highest prevalence was found in people over the age of 80 (70%). The result was similar to previous reports that described an increase in prevalence in elderly groups. Vargas-Arzola *et al*<sup>[3]</sup> studied 1010 individuals and found that the average percentage of *Demodex* in eyelashes was 20% (male 57%, female 43%). The number of affected cases increased with age: 64% in 76-85 years old, 75% in 86-95 years old, and 100% in ages over 95y. In our study, the prevalence increased up to 70% in ages over 80y. The reasons may include that elderly patients have a tendency for meibomian gland obstruction and poorer immune systems in addition to a decrease in healthy hygiene habits that could provide a good environment for *Demodex* growth.

We found that 69% of individuals with *Demodex* infestation as determined by microscopy had CD, while only 15.5% of individuals without *Demodex* had CD. This result was consistent with a previous study that suggested a high prevalence of *Demodex* in eyelashes with CD. Gao *et al*<sup>[4]</sup> found the *Demodex* in all cases with CD (n=32), but it was found in only in 22%

in individuals with clean eyelashes (n=23); they explained that this result was reasonable because even in the group with CD, cases with diffuse CD still had more positive *Demodex* prevalence rates compared with cases with sporadic CD. Furthermore, the MGD score was 4.0 in individuals with *Demodex* but was higher in individuals without *Demodex* (4.12). Wesolowska *et al*<sup>[9]</sup> also reported the prevalence of *Demodex* spp. in subjects with and without eye complaints, suggesting that blepharitis was similar (41.6% vs 40.2%, respectively, P=0.9). This may be because many eye conditions also present with eye discomfort, and many patients with ocular demodicosis are asymptomatic.

Türk *et al*<sup>[6]</sup> conducted a prospective study with 96 eyes from 48 blepharitis patients and 96 eyes from 48 normal subjects. D. follicullorum was found in 11 of 37 (29.73%) patients with blepharitis, it was found in 1 of 11 (9.09%) patients with blepharoconjunctivitis, and it was found in 2 of 48 (4.17%) persons in the healthy control group. Although many studies have reported that a Demodex infection is associated with blepharitis, Kaya *et al*<sup>[19]</sup> reported a prospective study of 500 individuals, 170 individuals had seborrheic blepharitis and 330 individuals were from the normal population<sup>[19]</sup>. Twelve eyelashes were taken from each individual. D. folliculorum was found in 28.8% (49/170) of patients with blepharitis and in 26.7% (88/330) of control patients; the difference was not statistically significant. Cengiz et al<sup>[24]</sup> studied 67 patients and determined that 53.1% of Demodex spp. positive patients had eritemato telangiectatic rosacea, and 21.9% had papulo-pustular type rosacea.

The results from almost all of the studies show an increasing prevalence trend for ocular *Demodex* in elderly patients. Our study and Wesolowska et al's<sup>[9]</sup> study were conducted on a hospital-based population; the results were quite similar (overall prevalence was 42% and 41%, respectively, and increased prevalence in ages over 70y to approximately 70% in both studies)<sup>[9]</sup>. Compared with the study of Vargas-Arzola *et al*<sup>[3]</sup> that was conducted on a normal population, the prevalence of ocular Demodex was lower. One reason that could explain the result was that in hospital-based studies, cases were selected from people who came to the ophthalmology clinic; thus, these subjects tended to have an ocular condition as well as blepharitis. The prevalence of ocular *Demodex* was 52% in blepharitis cases and 28.7% in a normal population in Germany, which was as high as many reported studies from developing countries. We can assume that socioeconomic status may not influence the prevalence of ocular Demodex.

Because of the anatomy of the face, eyelids are not accessible for routine cleansing, and this situation provides a favorable environment for *Demodex* mites to flourish. Rosacea patients have a high risk of developing blepharitis because rosacea creates a skin environment that congests all the oil-producing

#### Prevalence of ocular demodicosis in Bangkok, Thailand

glands necessary for healthy dermis and epidermis. Furthermore, *Demodex* mites can cause blepharitis by carrying bacteria, including *Streptococcus* and *Staphylococcus*, on their surface. Superantigens produced by bacteria are also implicated in the induction of rosacea. One study discussed a strong correlation among positive serum immunoreactivity to the 83-kDa and 62-kDa *bacillus* proteins, ocular *Demodex* infestation, facial rosacea, and blepharitis<sup>[25]</sup>.

Szkaradkiewicz *et al*<sup>[26]</sup> reported that some bacteria may be a co-pathogen of Demodex severe blepharitis. They studied the eyelashes of chronic blepharitis individuals and healthy individuals and found that Bacillus olerenius, which is a gram negative, rod-shaped, endospore-forming bacterium, was significantly different between each group. This corresponds with the previous study that noted that *B. olerenius* is associated with rosacea. Furthermore, Szkaradkiewicz et al<sup>[26]</sup> suggested that all the strains were sensitive to ciprofloxacin, doxycycline and gentamicin, and most strains showed a sensitivity to clindamycin. Treatment of ocular *Demodex* is still controversial; salicylic acid, selenium sulfide, metronidazole, crotamitone, lindane, tea tree oil, ivermectin and topical permethrin have been suggested<sup>[1]</sup>. In our study, we first examined eyelashes with a light microscope; we found just one case of D. brevis in a total of 42 cases. Examination with semi-nested PCR showed that D. brevis was also positive for one case. We can assume that microscopic evaluation can differentiate both species. The total prevalence was 42% in microscopic evaluation but was as high as 79% with PCR results. The prevalence of Demodex from PCR was nearly twice higher than with morphological detection. Interestingly, all cases that had CD were positive for Demodex mites by seminested PCR; however, some cases that were positive for PCR had no CD.

There are several limitations of this study. It was conducted with a small sample size (20 individuals in each age group), and the population was only patients at King Chulalongkorn Memorial Hospital, who might not represent the normal population in Thailand. This study could not analyze risk factors for developing demodicosis. However, this study was the first study to identify the prevalence of ocular *Demodex* infection in Thailand by microscopic examination, and we developed a semi-nested PCR method for *Demodex* DNA detection.

In conclusion, we reported a *Demodex* prevalence in 79% of the eyelashes examined by semi-nested PCR in all age groups. The percentage of *D. folliculorum* was 41% when examined by microscopic examination, which was the same as the PCR results, whereas *D. brevis* was found in only 1% of the sample examined. Prevalence increased with age and was found to be 70% in ages older than 80. CD is an important sign of ocular *Demodex* infection. Blepharitis symptoms cannot differentiate the causes of disease in patients with or without ocular *Demodex*.

## ACKNOWLEDGEMENTS

Foundation: Supported by National Science and Technology Development Agency (Thailand) for a Research Chair Grant. Conflicts of Interest: Kasetsuwan N, None; Kositphipat K, None; Busayarat M, None; Threekhan P, None; Preativatanyou K, None; Phumee A, None; Siriyasatien P, None. REFERENCES

1 Holzchuh FG, Hida RY, Moscovici BK, Villa Albers MB, Santo RM, Kara-Jose N, Holzchuh R. Clinical treatment of ocular *Demodex folliculorum* by systemic ivermectin. *Am J Ophthalmol* 2011;151(6):1030-1034.e1.

2 Kim JH, Chun YS, Kim JC. Clinical and immunological responses in ocular demodicosis. *J Korean Med Sci* 2011;26(9):1231-1237.

3 Vargas-Arzola J, Reyes-Velasco L, Segura-Salvador A, Marquez-Navarro A, Diaz-Chiguer DL, Nogueda-Torres B. Prevalence of *Demodex* mites in eyelashes among people of Oaxaca, Mexico. *Acta Microbiol Immunol Hung* 2012;59(2):257-262.

4 Gao YY, Di Pascuale MA, Li W, Liu DT, Baradaran-Rafii A, Elizondo A, Kawakita T, Raju VK, Tseng SC. High prevalence of *Demodex* in eyelashes with cylindrical dandruff. *Invest Ophthalmol Vis Sci* 2005;46(9):3089-3094. 5 Yun SH, Levin F, Servat J. *Demodex folliculitis* presenting as periocular vesiculopustular rash. *Orbit* 2013;32(6):370-371.

6 Türk M, Oztürk I, Sener AG, Küçükbay S, Afşar I, Maden A. Comparison of incidence of *Demodex folliculorum* on the eyelash follicule in normal people and blepharitis patients. *Turkiye Parazitol Derg* 2007;31(4):296-297. 7 Zhao YE, Wu LP, Hu L, Xu JR. Association of blepharitis with *Demodex*: a meta-analysis. *Ophthalmic Epidemiol* 2012;19(2):95-102.

8 Liang L, Ding X, Tseng SC. High prevalence of *demodex brevis* infestation in chalazia. *Am J Ophthalmol* 2014;157(2):342-348.e1.

9 Wesolowska M, Knysz B, Reich A, Blazejewska D, Czarnecki M, Gladysz A, Pozowski A, Misiuk-Hojlo M. Prevalence of *Demodex* spp. in eyelash follicles in different populations. *Arch Med Sci* 2014;10(2):319-324.
 10 Zhao YE, Guo N, Xun M, Xu JR, Wang M, Wang DL. Sociodemographic characteristics and risk factor analysis of *Demodex* infestation (Acari: Demodicidae). *J Zhejiang Univ Sci B* 2011;12(12):998-1007.

11 Sastre N, Ravera I, Ferreira D, Altet L, Sanchez A, Bardagi M, Francino O, Ferrer L. Development of a PCR technique specific for *Demodex injai* in biological specimens. *Parasitol Res* 2013;112(9):3369-3372.

12 Zhao YE, Ma JX, Hu L, Wu LP, De Rojas M. Discrimination between *Demodex folliculorum* (Acari: Demodicidae) isolates from China and Spain based on mitochondrial cox1 sequences. *J Zhejiang Univ Sci B* 2013;14(9):829-836.

13 Hu L, Zhao YE, Cheng J, Ma JX. Molecular identification of four phenotypes of human *Demodex* in China. *Exp Parasitol* 2014;142:38-42.

14 Zhao YE, Hu L, Ma JX. Molecular identification of four phenotypes of human *Demodex* mites (Acari: Demodicidae) based on mitochondrial 16S rDNA. *Parasitol Res* 2013;112(11):3703-3711.

15 Murillo N, Aubert J, Raoult D. Microbiota of *Demodex* mites from rosacea patients and controls. *Microb Pathog* 2014;71-72:37-40.

16 Porta Guardia CA. *Demodex folliculorum*: its association with oily skin surface rather than rosacea lesions. *Int J Dermatol* 2015;54(1):e14-e17.

# Int J Ophthalmol, Vol. 10, No. 1, Jan.18, 2017 www.ijo.cn Tel:8629-82245172 8629-82210956 Email:ijopress@163.com

17 Gokce C, Aycan-Kaya O, Yula E, Ustun I, Yengil E, Sefil F, Rizaoglu H, Gultepe B, Bayram F. The effect of blood glucose regulation on the presence of opportunistic *Demodex folliculorum* mites in patients with type 2 diabetes mellitus. *J Int Med Res* 2013;41(5):1752-1758.

18 Keskin Kurt R, Aycan Kaya O, Karateke A, Silfeler DB, Soylu Karapinar O, Akkoca AN, Hakverdi AU. Increased density of *Demodex folliculorum* mites in pregnancies with gestational diabetes. *Med Princ Pract* 2014;23 (4):369-372.

19 Kaya S, Selimoglu MA, Kaya OA, Ozgen U. Prevalence of *Demodex folliculorum* and *Demodex brevis* in childhood malnutrition and malignancy. *Pediatr Int* 2013;55(1):85-89.

20 Damian D, Rogers M. *Demodex* infestation in a child with leukaemia: treatment with ivermectin and permethrin. *Int J Dermatol* 2003;42(9): 724-726.

21 Vithayasai P, Vithayasai V. Clinical manifestations of 174 AIDS cases in Maharaj Nakorn Chiang Mai Hospital. *J Dermatol* 1993;20(7):389-393.

22 Inci M, Kaya OA, Inci M, Yula E, Gokce H, Rifaioglu MM, Demirtaș O,

Yengil E. Investigating *Demodex folliculorum* in patients with urological cancer. *Turkiye Parazitol Derg* 2012;36(4):208-210.

23 Kosik-Bogacka DI, Lanocha N, Lanocha A, Czepita D, Grobelny A, Zdziarska B, Kalisińska E. *Demodex folliculorum* and *Demodex brevis* in healthy and immunocompromised patients. *Ophthalmic Epidemiol* 2013;20(3):159-163.

24 Cengiz ZT, Yilmaz H, Ozkol HU, Ekici A, Odemis N. The prevalence of *Demodex* sp. in patients admitted to the parasitology laboratory of the Dursun Odabas Medical Center in Yuzuncu Yil University, Van. *Turkiye Parazitol Derg* 2014;38(1):9-11.

25 Liu J, Sheha H, Tseng SC. Pathogenic role of *Demodex* mites in blepharitis. *Curr Opin Allergy Clin Immunol* 2010;10(5):505-510.

26 Szkaradkiewicz A, Chudzicka-Strugala I, Karpinski TM, Goslinska-Pawlowska O, Tulecka T, Chudzicki W, Szkaradkiewicz AK, Zaba R. *Bacillus oleronius* and *Demodex* mite infestation in patients with chronic blepharitis. *Clin Microbiol Infect* 2012;18(10):1020-1025.