Clinical Research 

## Staged lensectomy and vitrectomy in the management of stage 5C retinopathy of prematurity with corneal opacification: long-term follow up

Ping Fei, Ting-Yi Liang, Jie Peng, Yu Xu, Jia Luo, Qi Zhang, Jia-Kai Li, Jiao Lyu, Pei-Quan Zhao

Department of Ophthalmology, Xinhua Hospital, Affiliated to Shanghai Jiao Tong University School of Medicine, Shanghai 200092, China

**Correspondence to:** Pei-Quan Zhao. Department of Ophthalmology, Xinhua Hospital, Affiliated to Shanghai Jiao Tong University School of Medicine, No.1665, Kongjiang Road, Shanghai 200092, China. zhaopeiquan@xinhuamed. com.cn

Received: 2021-11-03 Accepted: 2022-01-27

### Abstract

• **AIM:** To verify the feasibility and safety of staged lensectomy and vitrectomy in stage 5C retinopathy of prematurity (ROP) with corneal opacification.

• **METHODS:** This was a retrospective, interventional, consecutive case series. Twenty-two eyes of 18 stage 5C ROP patients with corneal opacification were included. Regular combined lensectomy and vitrectomy were not prescribed due to the invisible fundus. Staged lensectomy and posterior vitrectomy were performed. The anatomical and visual outcomes were reviewed at the final follow-up visit.

• RESULTS: The mean gestational age of ROP patients was 29.3±1.6wk (range: 27-32wk), comprising 8 males and 10 females. The average birth weight was 1363.0±300.0 g. All the eyes had corneal opacity and flat or disappeared anterior chambers pre-operatively. Two eyes had complicated cataract and 7 eyes had retrolental fibroplasia. Six eyes had posterior pupillary synechiae or membranes. Seven (31.8%) eyes had vascularly active retinas. The average interval between two procedures was 6.8±4.6mo (2.5-18.5mo). After surgeries, all the patients had normal anterior chambers. Fourteen eyes had clear corneas. The intraocular pressure of 3 eyes with glaucoma was controlled by medication. Two eyes had ocular phthisis. The retina was reattached in 3 eyes and partially attached in 11 eyes. Visual acuity ranged from no light perception to hand motion.

• CONCLUSION: Staged lensectomy and vitrectomy

are procedures that can halt progression to further complications and preserve some useful eyesight in stage 5C ROP patients with corneal opacification. The earlier the lensectomy is performed, the better the prognosis is.

• **KEYWORDS:** lensectomy; vitrectomy; staged surgery; retinopathy of prematurity; corneal opacification; retinal detachment

### DOI:10.18240/ijo.2022.09.05

**Citation:** Fei P, Liang TY, Peng J, Xu Y, Luo J, Zhang Q, Li JK, Lyu J, Zhao PQ. Staged lensectomy and vitrectomy in the management of stage 5C retinopathy of prematurity with corneal opacification: long-term follow up. *Int J Ophthalmol* 2022;15(9):1437-1443

### INTRODUCTION

**R** etinopathy of prematurity (ROP) is an avoidable cause of childhood blindness<sup>[1]</sup>. Undergoing screening protocols and meticulous examinations by an experienced ophthalmologist is one of the main approaches that could reduce the burden of this type of blindness<sup>[2]</sup>. However, later presentation is significantly associated with more advanced ROP. In developing countries and even in rural areas, quite a few patients are still not referred to ophthalmologists until leukocoria is noticed mainly due to lack of routine screening for ROP<sup>[3-6]</sup>.

The surgical techniques for stage 5 ROP are demanding<sup>[7]</sup>. Successful anatomical results after surgery are only seen in 9%-45% of cases and, even with a successful anatomical result, the visual outcome may be limited<sup>[8-9]</sup>. Stage 5 ROP was defined as 3 subcategories, according to the International Classification of Retinopathy of Prematurity, 3<sup>rd</sup> edition, in terms of their anterior and posterior configurations. Stage 5C, was defined as total retinal detachment of closed-funnel configuration accompanied by anterior segment changes (*e.g.*, marked anterior chamber shallowing, iridocorneolenticular adhesions, corneal opacification)<sup>[10]</sup>. There are several studies about surgical management of stage 5 ROP <sup>[11-13]</sup>. However, there is few studies about the management of stage 5C ROP with corneal opacification, which called for urgent surgery to

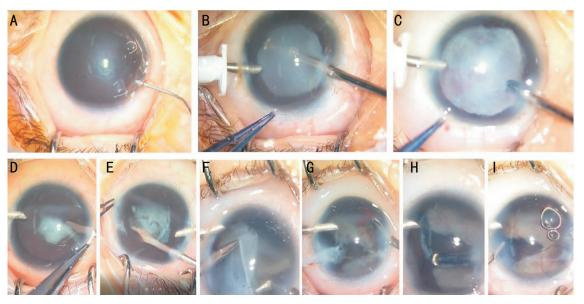

**Figure 1 Surgical procedures of staged lensectomy (A-C) and vitrectomy (D-I)** A: Inject viscoelastics into the anterior chamber to separate the anterior and posterior iris synechiae; B: Trim the edge of the iris to enlarge the pupil; C: Perform lensectomy; D: Make limbal ports; E: Separate the iris synechiae and enlarge the pupil; F, G: Remove the pre-retinal tissue completely without retinal break formation; H: Trim the residual fibrous membrane with a vitreous cutter; I: Inject the viscoelastic solution to achieve retinal reattachment and to maintain eyeball pressure.

resolve the complications, but is more challenging to manage due to the invisible fundus<sup>[14-15]</sup>. Whether and how to perform surgeries in these cases remain questionable. Regular combined lensectomy and vitrectomy were not advocated due to the corneal opacity and invisible fundus. Here, we presented a series of cases in which staged lensectomy and vitrectomy were performed. Thereafter, the long-term anatomical and visual outcomes were analyzed.

### SUBJECTS AND METHODS

**Ethical Approval** This study was approved by the Ethics Committee of Xinhua Hospital, Affiliated to Shanghai Jiao Tong University School of Medicine, Shanghai, China. All parents of the patients provided informed consent before the surgeries were undertaken. Written informed consent was also obtained from the parents for the enrollment of their children in the study.

**Study Design** This study was a retrospective, interventional, consecutive case series. Twenty-two eyes of 18 stage 5C ROP patients with corneal opacification who underwent staged lensectomy and vitrectomy at Xinhua Hospital, Affiliated to Shanghai Jiao Tong University School of Medicine, Shanghai, China, from 2008 to 2017 were included in this analysis.

All patients underwent comprehensive examinations. Preoperative clinical findings, including the patients' gestational age at birth and surgeries, birth weight, gender, manner of delivery, ROP status, pre- and post-operative status, and treatment were recorded.

We performed staged lensectomy and posterior vitrectomy in all 22 eyes. Lensectomy was performed firstly to avoid further deterioration. Topical steroids were applied to reduce the corneal edema after lensectomy. Vitrectomy was advocated if

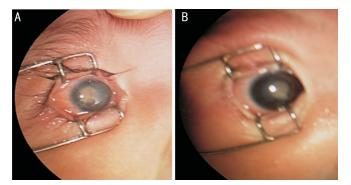

**Figure 2 Corneal status of stage 5C ROP patient before and after surgery** A: Before operation, opaque cornea and flat anterior chamber; B: After staged lensectomy and vitrectomy, clear cornea and formed anterior chamber. ROP: Retinopathy of prematurity.

the corneal edema improved and the fundus was visible during the follow up after lensectomy. All the patients were operated on by one surgeon (Zhao PQ). All the eyes were followed for at least three years post-operatively (average 8.9±2.6y).

**Surgical Procedures** Staged lensectomy and vitrectomy (Figure 1).

Primary procedure: lensectomy (Online supplementary Video 1): 1) Apply the two-port limbal approach; 2) Drain the subretinal fluid to soften the eyeball if necessary. Then, inject viscoelastics into the anterior chamber to separate the anterior and posterior iris synechiae. Trim the edge of the iris to enlarge the pupil. 3) Perform lensectomy; 4) Remove the anterior capsule and aspirate the lens material under low suction using the vitrectomy cutter.

Second procedure: vitrectomy (Figure 2, Online supplementary Video 2).

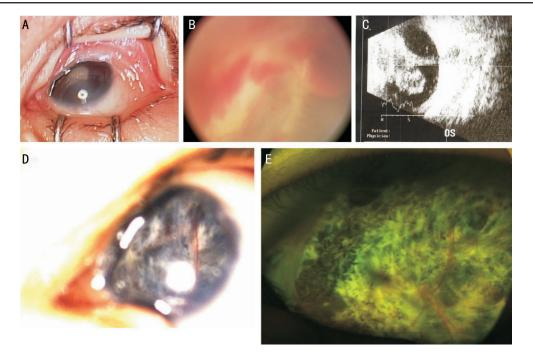

**Figure 3 Patient of staged 5C ROP before (A-C) and after surgery (D, E)** A: Corneal edema and flat anterior chamber; B: Total retinal detachment with vascularly active status; C: Ultrasound showed closed funnel of TRD; D: Clear cornea after surgery; E: Retina partly attached. ROP: Retinopathy of prematurity.

Vitrectomy was performed when the corneal edema alleviated and did not obscure the view of the retina and/or the retina turned vascularly inactive. 1) Apply the three-port limbal approach; 2) Remove the pre-retinal tissue completely without retinal break formation using 23/25G intraocular forceps and scissors through bimanual dissection under coaxial illumination of the microscope; 3) Inject the viscoelastic solution to achieve retinal reattachment and to maintain the eyeball pressure at the end of the surgery. Use silicone oil tamponade in the surgery if retinal break was present during vitrectomy. 4) Suture the sclerotomies.

Follow-up examinations were conducted periodically. The anatomical outcomes were evaluated, including retinal status, cornea, and anterior chambers (Figure 3). Visual acuity was measured accordingly, marked as hand motion (HM), light perception (LP), and no light perception (NLP).

### RESULTS

The demographics of the patients are presented in Table 1. Twenty-two eyes of 18 stage 5C ROP patients with advanced complications were included in this study. Eight patients were males and 10 were females. Their birth weight ranged from 940 to 2000 g (mean 1363.0 $\pm$ 300.0 g). Gestational age (GA) at birth ranged from 27 to 32wk (mean 29.3 $\pm$ 1.6wk). The average corrected GA at the time of the first surgery was 73.6 $\pm$ 18.0wk (ranging from 50 to 123wk). The average corrected GA at the secondary vitrectomy was 102.4 $\pm$ 21.3wk (ranging from 69 to 143wk). The mean interval between the two surgeries was 6.8 $\pm$ 4.6mo (2.5-18.5mo).

Before lensectomy, all 22 eyes had corneal opacity and flat or disappeared anterior chambers. Eighteen eyes had corneal edema and the remaining 4 eyes had corneal nebula. Two eyes had complicated cataract and 7 eyes had retrolental fibroplasia. Six eyes had posterior pupillary synechiae or membranes. Seven (40%) eyes had vascularly active retinas.

During long-term follow-up after the two procedures, all the patients formed an anterior chamber. Fourteen eyes had clear corneas after surgery, while 8 eyes retained their corneal opacity. Three eyes had secondary glaucoma, which was controlled by medical treatment. Two eyes had ocular phthisis. The retina was reattached in 3 eyes and partially attached in 11 eyes. The retina of the remaining 8 eyes were detached, including 6 open-open or partially open funnel configurations but expanding and 2 closed configuration detachments. Visual acuities ranged from NLP to HM (Table 2). There were no statistical differences between the mean intervals of the staged surgeries among different groups of post-operative retinal status or the final visual acuity. Table 3 presents the demographics and outcomes of staged lensectomy and vitrectomy in individual patients.

### DISCUSSION

Surgical intervention in ROP has been described as early as 1977 by Treister and Machemer<sup>[16]</sup>. Two common surgery approaches used in stage 5 ROP are open-sky vitrectomy and closed vitrectomy<sup>[17]</sup>. Open-sky vitrectomy has the advantage of allowing two-hand dissection from a larger anterior incision; however, the maintenance of intraocular pressure

| No. of eyes/patients                              | 22/18                   |
|---|-------------------------|
| Male/female                                       | 8/10                    |
| OD/OS   | 12/10                   |
| GA (wk)   | 29.3±1.6 (27-32)        |
| BW (g)  | 1363.0±300.0 (940-2000) |
| Singleton/twin                                    | 12/6                    |
| CGA at first surgery (wk)                         | 73.6±18.0 (50-123)      |
| CGA at second surgery (wk)                        | 102.4±21.3 (69-143)     |
| Interval between two surgeries (mo)               | 6.8±4.6 (2.5-18.5)      |
| Follow-up (y)                                     | 8.9±2.6 (3-13)          |
| Pre-operative status, $n$ (%)                     |                         |
| Diagnosis (ROP stage 5)                           | 22 (100.0)              |
| Corneal edema/opacity                             | 22 (100.0)              |
| Corneal edema                                     | 18 (81.8)               |
| Corneal nebula                                    | 4 (18.2)                |
| Flat or disappeared AC                            | 22(100.0)               |
| Flat AC   | 11 (50.0)               |
| Disappeared AC                                    | 11 (50.0)               |
| Cataract  | 2 (9.1)                 |
| Pupillary synechia/membrane                       | 6 (27.3)                |
| Posterior synechia                                | 4 (18.2)                |
| Pupillary membrane                                | 2 (9.1)                 |
| Vascularly active retina                          | 7 (31.8)                |
| RLF   | 7 (31.8)                |
| Surgical procedure, $n$ (%)                       | 22 (100)                |
| Staged lensectomy+vitrectomy                      | 16 (72.7)               |
| Staged lensectomy+vitrectomy+membrane peeling     | 5 (22.7)                |
| Staged lensectomy+vitrectomy+silicone oil tampona | ide 1 (4.5)             |

OD: The right eye; OS: The left eye; GA: Gestational age; BW: Birth weight; CGA: Corrected gestational age; ROP: Retinopathy of prematurity; AC: Anterior chamber; RLF: Retrolental fibroplasia.

 Table 2 Visual outcomes and prevalence of complications in eyes

 with reattached and detached retinas

| Outcomes  | n (%)               |
|---|---------------------|
| Final retinal status                              |                     |
| Attached  | 3 (13.6)            |
| Partly attached                                   | 11 (50.0)           |
| Open-open or partially open funnel configurations | 6 (27.3)            |
| Closed configuration detachments                  | 2 (9.1)             |
| Complications                                     |                     |
| Secondary glaucoma                                | 3 (13.6)            |
| Phthisis  | 2 (9.1)             |
| Corneal opacity (pre/post-operative)              | 22 (100.0)/8 (36.4) |
| Retinal break                                     | 1 (4.5)             |
| Visual acuities                                   |                     |
| HM  | 8 (36.4)            |
| LP  | 5 (22.7)            |
| NLP   | 3 (13.6)            |

HM: Hand motion; LP: Light perception; NLP: No light perception.

(IOP) during surgery may be difficult, and there is a risk of corneal rejection post-operatively after re-suturing the cornea. Due to this, the focus has gradually shifted to closed vitrectomy with or without lensectomy<sup>[18]</sup>.

Closed vitrectomy combined with lensectomy were performed in stage 5 ROP with retrolental fibroplasia or other complications, such as a flat anterior chamber or cataract. Whether surgical intervention is necessary in these cases remains questionable<sup>[19]</sup>. When making a surgical decision, controversies still exist regarding when the surgery should be performed and which surgical techniques are the most beneficial for the treatment of stage 5 ROP with advanced complications. Combined vitrectomy and lensectomy are not advocated for stage 5C ROP eyes with invisible fundus due to corneal opacity.

In this study, we recommended staged lensectomy and vitrectomy as an alternative choice. Lensectomy was performed first. Then, vitrectomy was recommended if the corneal opacity was alleviated and the fundus was visible during the follow-up period after lensectomy.

In our case series, all the stage 5C ROP cases had flat or disappeared anterior chambers, which indicated an urgent need for lensectomy to avoid permanent corneal damage. However, all the eyes had corneal opacity due to corneal edema or dense corneal nebula, which made it difficult to view the fundus clearly to perform vitrectomy. Additionally, in our case series, 7 eyes had vascularly active retinas. If vitrectomy is performed when the retina is vascularly, severe complications such as vitreous hemorrhage may occur<sup>[20]</sup>. Gopal et al<sup>[11]</sup> and Fuchino *et al*<sup>[21]</sup> suggested that since the disease was more</sup>vascularly active in babies less than 6 months of age, operating within 6mo has a marked risk of post-operative hemorrhages. Machemer and DeJuan<sup>[22]</sup> and Cusick et al<sup>[8]</sup> reported a higher success rate when babies were operated after six months of age. Anti-angiogenic treatment can possibly be an adjunctive therapy for vascularly active retina<sup>[23-24]</sup>, however, eyes must be monitored closely since intense fibrous contraction with complex retinal detachments can occur<sup>[25]</sup>. Staged lensectomy can rescue the cornea in stage 5C ROP and also avoid the risk of post-operative hemorrhages when the retina is vascularly active. The mean interval between the two staged surgeries in our study was 6.8±4.6mo, ranging from 2.5 to 18.5mo, which depended on the status of the corneal opacity and the vascular activity of the retina. Treatment with topical anti-inflammatory drops may be considered after lensectomy to reduce the corneal edema.

In our case series, all the patients had normal anterior chambers after surgery. Fourteen out of 22 eyes had clear corneas post-operatively. Secondary glaucoma has been reported to be another complication of ROP<sup>[26-27]</sup>, in our study, 3 cases had complicated glaucoma and were under medical control. Fourteen (63.6%) eyes obtained at least partial retinal reattachment after the second procedure, the successful anatomical result was higher than the result (57%) reported in the previous study with 87 eyes by Choi and Yu<sup>[28]</sup>.

|                  |                               |        |                      |  |                       |         | ()                            |                                  |  |                  |                    |                 | Pre-(                      | operative c. | Pre-operative complications                 |                             |   | Po | Post-operative status                 | status                  |                             |
|------------------|-------------------------------|--------|----------------------|--|-----------------------|---------|-------------------------------|----------------------------------|--|------------------|--------------------|-----------------|----------------------------|--------------|---|-----------------------------|---|----|---------------------------------------|-------------------------|-----------------------------|
| Eye Pat<br>No. N | Eye Patient Gender<br>No. No. |        | birth BW<br>(wk) (g) | <ul><li>W Single fetation/</li><li>multifetation</li></ul> | Way of E.<br>delivery | Eye opt | OUA at<br>operation-1<br>(wk) | OUA at 1<br>operation- 2<br>(wk) | Interval between<br>2 operations<br>(mo) | Follow-up<br>(y) | Diagnosis<br>stage | Corneal opacity | Flat/<br>disappeared<br>AC | Cataract     | Pupillary<br>Cataract membrane/<br>synechia | Vascularly<br>active retina |   | I  | Post-operative V<br>retinal status fo | VA at last<br>follow-up | Complications               |
| _                | _                             | M 2    | 29 1400              | 00 Single  |                       | Ð       | 55                            | 69                               | 3  | ~                | s                  | +               | ŧ                          | +            |   | +                           | Staged lensectomy<br>vitrectomy                               | +  | Partly attached                       | ΜH                      |                             |
| 2                | 7                             | M<br>2 | 28 1300              | 00 Twin  | 0<br>>                | QD      | 53                            | 74                               | 5  | 6                | 5                  | +               | ‡                          |              |   | +                           | Staged lensectomy<br>vitrectomy                               | +  | Open funnel                           | LP                      |                             |
| ŝ                | ŝ                             | M<br>3 | 30 1400              | 00 Twin  | C<br>C                | OD      | 74                            | 113                              | 6  | 10               | 5                  | ‡               | ‡                          |              |   |                             | Staged lensectomy + vitrectomy                                |    | Open funnel                           | LP                      | Comeal opacity              |
| 4                | 4                             | F 3    | 31 2000              | 00 Single  | 0                     | SO      | 62                            | 95                               | Ζ  | 10               | 2                  | ‡               | ‡                          |              | ‡   | +                           | Staged lensectomy +<br>vitrectomy + membrane<br>peeling       |    | Partly attached                       | MH                      | Comeal opacity              |
| 5                | 5                             | F 2    | 29 1200              | 00 Single  | 0                     | OD      | 82                            | 93                               | 2.5                                      | 6                | ŝ                  | +               | +                          |              |   | +                           | Staged  |    | Open funnel                           | LP                      |                             |
| 9                | 9                             | 3<br>F | 30 940               | 0 Single   | C<br>C                | SO      | 101                           | III                              | 2.5                                      | 6                | Ś                  | ‡               | ŧ                          | +            |   | +                           | Staged lensectomy + vitrectomy                                |    | Open funnel                           | NLP                     | Comeal opacity              |
| 4                | 7                             | F<br>2 | 29 1500              | 00 Single  | 0<br>>                | SO      | 50                            | 59                               | 2  | 9                | S                  | +               | ‡                          |              |   |                             | Staged lensectomy vitrectomy                                  | +  | Closed funnel                         | LP                      | Corneal opacity             |
| ∞                | 8                             | Э      | 32 1500              | 00 Swin  | C<br>C                | SO      | 69                            | 06                               | 5  | 6                | ŝ                  | ‡               | ‡                          |              |   | +                           | Staged lensectomy vitrectomy                                  | +  | Open funnel                           | NLP                     |                             |
| 6                | 6                             | M 2    | 28 1000              | 00 Single  | 0<br>>                | OD      | 83                            | 100                              | 4  | 12               | S                  | +               | +                          |              | +   | +                           | Staged lensectomy vitrectomy                                  | +  | Attached                              | MH                      |                             |
| 10               |                               |        |                      |  | C                     | SO      | 83                            | 105                              | 5  | 12               | ŝ                  | +               | +                          |              |   |                             | Staged lensectomy + vitrectomy                                |    | Partly attached                       | МН                      | Phthisis                    |
| 1                | 10                            | M 2    | 28 1400              | 00 Single  | 0<br>>                | OD      | 85                            | 101                              | 4  | 6                | ŝ                  | +               | ŧ                          |              | +   | +                           | Staged lensectomy +<br>vitrectomy + membrane<br>peeling       |    | Closed funnel                         | NLP                     |                             |
| 12               |                               |        |                      |  | C                     | SO      | 85                            | 108                              | 5.5                                      | 6                | S                  | +               | ‡                          |              | +   | +                           | Staged<br>vitrector   |    | Partly attached                       | MH                      | Glaucoma                    |
| 13 1             | Ξ                             | F 2    | 28 1900              | 00 Single  | 0                     | OD      | 123                           | 140                              | 4  | 10               | ŝ                  | +               | +                          |              |   | +                           | Staged lensectomy + vitrectomy                                |    | Partly attached                       | NLP                     | Phthisis<br>Corneal opacity |
| 14 1             | 12                            | Э      | 32 1150              | 50 Twin  | 0<br>C                | OD      | 92                            | 127                              | 8  | 11               | S                  | +               | ‡                          |              | ‡   |                             | Staged lensectomy vitrectomy                                  | +  | Partly attached                       | MH                      |                             |
| 15 1             | 13                            | 3<br>F | 32 1400              | 00 Single  | 0<br>>                | OD      | 84                            | 103                              | 4.5                                      | 6                | Ś                  | +               | +                          |              |   | +                           | Staged lensectomy vitrectomy                                  | +  | Attached                              | LP                      | Glaucoma<br>Corneal opacity |
| 16               |                               |        |                      |  | U                     | SO      | 71                            | 94                               | 5.5                                      | 6                | 5                  | +               | ‡                          |              |   | +                           | Staged lensectomy vitrectomy                                  | +  | Partly attached                       | МН                      |                             |
| 17 1             | 14                            | M<br>2 | 29 1000              | 00 Twin  | C<br>C                | SO      | 67                            | 127                              | 15                                       | 13               | 5                  | +               | +                          |              |   |                             | Staged lensectomy vitrectomy                                  | +  | Attached                              | MH                      | Glaucoma<br>Corneal opacity |
| 18 1             | 15                            | 3<br>3 | 30 1750              | 50 Twin  | C<br>C                | OD      | 72                            | 84                               | 0  | 6                | ŝ                  | +               | +                          |              |   | +                           | Staged lensectomy +<br>vitrectomy + membrane<br>peeling       |    | Partly attached                       | NLP                     |                             |
| 19 1             | 16                            | M<br>2 | 29 1450              | 50 Single  | >                     | SO      | 63                            | 143                              | 18.5                                     | 12               | ŝ                  | +               | +                          |              | +   |                             | Staged lensectomy +<br>vitrectomy + silicone oil<br>tamponade |    | Partly attached                       | LP                      | Retinal break               |
| 20 1             | 17                            | M 2    | 27 1150              | 50 Single  | 0                     | OD      | 57                            | 114                              | 14                                       | 4                | 5                  | +               | +                          |              |   |                             | Staged lensectomy + vitrectomy                                |    | Open funnel                           | LP                      | Comeal opacity              |
| 21               |                               |        |                      |  | 0                     | SO      | 57                            | 114                              | 14                                       | 4                | 5                  | +               | +                          |              |   |                             | Staged lensectomy<br>vitrectomy                               | +  | Partly attached                       | LP                      |                             |
| 22 1             | 18                            | F<br>2 | 27 1100              | 00 Single  | 0<br>>                | OD      | 52                            | 88                               | 8  | 3                | S                  | +               | +                          |              |   |                             | Staged lensectomy + vitrectomy                                |    | Partly attached                       | МН                      |                             |

# Table 3 The demographics and outcomes of staged lensectomy and vitrectomy in individual patients

# Int J Ophthalmol, Vol. 15, No. 9, Sep.18, 2022 www.ijo.cn Tel: 8629-82245172 8629-82210956 Email: ijopress@163.com

The authors also demonstrated that staged lensectomy and vitrectomy for stage 5C ROP with opaque cornea might be beneficial in helping preserve vision. The purpose of the surgeries is to rescue the cornea and even partly attach the retina with less complications<sup>[29]</sup>. Surgical intervention may prevent further ocular atrophy, improve the appearance of the eye, and somehow restore visual function (*e.g.*, perception of light)<sup>[30]</sup>, which is very important to the patients with low-vision.

Our study has several limitations. First, it was a retrospective and non-comparative consecutive case series study. Second, the study was based on one surgeon's experience.

In conclusion, the management of the condition of stage 5C ROP patients with flat anterior chamber and central corneal opacity is challenging. Staged lensectomy and posterior vitrectomy are procedures that can prevent further complications, such as corneal endothelium decompensation, leukoma, and secondary glaucoma. Surgical intervention can achieve a favorable retinal status to some extent and preserve some useful eyesight in advanced ROP cases.

### ACKNOWLEDGEMENTS

The authors thank all the patients who were enrolled in the study.

**Foundations:** Supported by the National Natural Science Foundation of China (No.81770963; No.81770964).

Conflicts of Interest: Fei P, None; Liang TY, None; Peng J, None; Xu Y, None; Luo J, None; Zhang Q, None; Li JK, None; Lyu J, None; Zhao PQ, None. REFERENCES

- Dogra MR, Katoch D, Dogra M. An update on retinopathy of prematurity (ROP). *Indian J Pediatr* 2017;84(12):930-936.
- 2 Gold RS. ROP risk management 2021. Curr Opin Ophthalmol 2021;32(5):494-497.
- 3 Azad R, Chandra P, Gangwe A, Kumar V. Lack of screening underlies most stage-5 retinopathy of prematurity among cases presenting to a tertiary eye center in India. *Indian Pediatr* 2016;53(Suppl 2):S103-S106.
- 4 Dou GR, Li MH, Zhang ZF, Lu YN, Zhu YN, Wang HY, Wang J, Wang XJ, Fan J, Wang YS. Demographic profile and ocular characteristics of stage 5 retinopathy of prematurity at a referral center in Northwest China: implications for implementation. *BMC Ophthalmol* 2018;18(1):307.
- 5 Sanghi G, Dogra MR, Katoch D, Gupta A. Demographic profile of infants with stage 5 retinopathy of prematurity in North India: implications for screening. *Ophthalmic Epidemiol* 2011;18(2):72-74.
- 6 Sen P, Wu WC, Chandra P, Vinekar A, Manchegowda PT, Bhende P. Retinopathy of prematurity treatment: Asian perspectives. *Eye (Lond)* 2020;34(4):632-642.
- 7 Karacorlu M, Hocaoglu M, Sayman Muslubas I, Arf S. Long-term functional results following vitrectomy for advanced retinopathy of

prematurity. Br J Ophthalmol 2017;101(6):730-734.

- 8 Cusick M, Charles MK, Agrón E, Sangiovanni JP, Ferris FL 3rd, Charles S. Anatomical and visual results of vitreoretinal surgery for stage 5 retinopathy of prematurity. *Retina* 2006;26(7):729-735.
- 9 Mintz-Hittner HA, O'Malley RE, Kretzer FL. Long-term form identification vision after early, closed, lens ectomy-vitrectomy for stage 5 retinopathy of prematurity. *Ophthalmology* 1997;104(3):454-459.
- 10 Chiang MF, Quinn GE, Fielder AR, *et al.* International classification of retinopathy of prematurity, third edition. *Ophthalmology* 2021;128(10):e51-e68.
- 11 Gopal L, Sharma T, Shanmugam M, Badrinath SS, Sharma A, Agraharam SG, Choudhary A. Surgery for stage 5 retinopathy of prematurity: the learning curve and evolving technique. *Indian J Ophthalmol* 2000;48(2):101-106.
- 12 Rajan RP, Kannan NB, Sen S, Lavanya C, Jena S, Kumar K, Vijayalakshmi P, Ramasamy K. Clinico-demographic profile and outcomes of 25-gauge vitrectomy in advanced stage 5 retinopathy of prematurity. *Graefes Arch Clin Exp Ophthalmol* 2021;259(7):1695-1701.
- 13 Chandra P, Kumawat D, Tewari R. Hybrid clear corneal micro-incision surgical technique for stage 5 retinopathy of prematurity. *Indian J Ophthalmol* 2019;67(6):936-938.
- 14 Lai YH, Chen HL, Yang SN, Chang SJ, Chuang LY, Wu WC. The characteristics of premature infants with transient corneal haze. *PLoS One* 2018;13(3):e0195300.
- 15 Nieves-Moreno M, Yeo D, Patel HI, Reddy MA. The frequency of severe corneal opacities in premature infants. J Am Assoc Pediatr Ophthalmol Strabismus 2021;25(4):221.e1-221.e5.
- 16 Treister G, Machemer R. Results of vitrectomy for rare proliferative and hemorrhagic diseases. *Am J Ophthalmol* 1977;84(3):394-412.
- 17 Sen P, Jain S, Bhende P. Stage 5 retinopathy of prematurity: an update. *Taiwan J Ophthalmol* 2018;8(4):205-215.
- 18 Hirose T, Katsumi O, Mehta MC, Schepens CL. Vision in stage 5 retinopathy of prematurity after retinal reattachment by open-sky vitrectomy. *Arch Ophthalmol* 1993;111(3):345-349.
- 19 Clarkson JG, Jacobson SG, Frazier-Byrne S, Flynn JT. Evaluation of eyes with stage-5 retinopathy of prematurity. *Graefes Arch Clin Exp Ophthalmol* 1989;227(4):332-334.
- 20 Sen P, Bhende P, Sharma T, Gopal L, Maitray A, Shah P, Oke Y. Surgical outcomes of microincision vitrectomy surgery in eyes with retinal detachment secondary to retinopathy of prematurity in Indian population. *Indian J Ophthalmol* 2019;67(6):889-895.
- 21 Fuchino Y, Hayashi H, Kono T, Ohshima K. Long-term follow-up of visual acuity in eyes with stage 5 retinopathy of prematurity after closed vitrectomy. *Am J Ophthalmol* 1995;120(3):308-316.
- 22 Machemer R, DeJuan E. Retinopathy of prematurity: approaches to surgical therapy. *Aust N Z J Ophthalmol* 1990;18(1):47-56.
- 23 Hartnett ME, Toth CA. Experimental evidence behind clinical trial outcomes in retinopathy of prematurity. *Ophthalmic Surg Lasers Imaging Retina* 2019;50(4):228-234.

- 24 Iwahashi C, Utamura S, Kuniyoshi K, Sugioka K, Konishi Y, Wada N, Kusaka S. Factors associated with reactivation after intravitreal bevacizumab or ranibizumab therapy in infants with retinopathy of prematurity. *Retina* 2021;41(11):2261-2268.
- 25 Yonekawa Y, Wu WC, Nitulescu CE, Chan RVP, Thanos A, Thomas BJ, Todorich B, Drenser KA, Trese MT, Capone A Jr. Progressive retinal detachment in infants with retinopathy of prematurity treated with intravitreal bevacizumab or ranibizumab. *Retina* 2018;38(6):1079-1083.
- 26 Nudleman E, Muftuoglu IK, Gaber R, Robinson J, Drenser K, Capone A, Trese MT. Glaucoma after lens-sparing vitrectomy for advanced

retinopathy of prematurity. Ophthalmology 2018;125(5):671-675.

- 27 Senthil S, Balijepalli P, Garudadri C, Jalali S. Clinical presentation and management outcomes of coexistent congenital glaucoma and retinopathy of prematurity. *J Glaucoma* 2019;28(1):20-26.
- 28 Choi MY, Yu YS. Anatomical and visual results of vitreous surgery for advanced retinopathy of prematurity. *Korean J Ophthalmol* 1998;12(1):60-67.
- 29 Prost ME. Results of treatment of retinal detachment in active stage-5 retinopathy of prematurity. *Klin Oczna* 2003;105(6):387-391.
- 30 Kusaka S. Current concepts and techniques of vitrectomy for retinopathy of prematurity. *Taiwan J Ophthalmol* 2018;8(4):216-221.