# Flapless one-knot suture: a novel surgical technique for transscleral fixation of C-loop intraocular lenses

Qing-Qing Long<sup>1</sup>, Bao-Jiang Li<sup>2</sup>

<sup>1</sup>Department of Ophthalmology, Gongli Hospital of Shanghai Pudong New Area, Shanghai 200135, China

<sup>2</sup>Department of Ophthalmology, Shanghai General Hospital, Shanghai Jiao Tong University School of Medicine, Shanghai 200080, China

**Correspondence to:** Bao-jiang Li. Department of Ophthalmology, Shanghai General Hospital, No.100 Haining Road, Hongkou District, Shanghai 200080, China. libaojiang2000@163.com Received: 2022-11-28 Accepted: 2023-03-27

## Abstract

• AIM: To describe a novel suture approach for transscleral fixation of C-loop intraocular lenses (IOL) and to compare the surgical outcomes with the four-haptics posterior chamber (PC)-IOL technique.

• **METHODS:** We retrospectively analyzed 16 eyes of 16 patients who underwent transscleral fixation of C-loop PC-IOLs using a flapless one-knot suture technique, which were followed up for longer than 17mo. In this technique, the capsulorless IOL was suspended using a single suture for transscleral fixation of four feet. Then we compared its surgical outcomes and complications with the four-haptics PC-IOLs using the Student's *t* test and Chi-square test.

• RESULTS: Sixteen patients of 16 eyes with a mean age of 58.3±10.1y (42-76y) who received transscleral C-loop IOL implantation due to trauma, vitrectomy, or cataract surgery with inadequate capsule support showed improved visual acuity. The difference was not significant between two IOLs except the surgery time (P>0.05). The mean operation times of C-loop IOL surgery was 24.1±1.83min and 31.3±4.47min of the four-haptics PC-IOL method (P<0.0001). In the C-loop IOLs group, there was statistical difference between the preoperative and the postoperative UCVA (logMAR, 1.20±0.50 vs 0.57±0.32, P=0.0003). There was no statistical difference between the preoperative and the postoperative BCVA (logMAR, 0.66±0.46 vs 0.40±0.23, P=0.056). However, there was no statistically significant difference in postoperative UCVA and BCVA between the two IOLs (P>0.05). We did not detect any optic capture, IOL decentration or dislocation, suture exposed, or cystoid macular edema in patients underwent C-loop IOLs surgery.

• **CONCLUSION:** The novel flapless one-knot suture technique for transscleral fixation of C-loop IOL is a simple, reliable, and stable technique.

• **KEYWORDS:** C-loop; intraocular lens implantation; lens dislocation; transscleral fixation; four-haptics intraocular lens

### DOI:10.18240/ijo.2023.05.10

**Citation:** Long QQ, Li BJ. Flapless one-knot suture: a novel surgical technique for transscleral fixation of C-loop intraocular lenses. *Int J Ophthalmol* 2023;16(5):736-742

## INTRODUCTION

The implantation of intraocular lenses (IOLs) during cataract removal is a widely performed surgical procedure, ranking among the most commonly executed operations globally<sup>[1]</sup>. The IOLs can be placed in anterior or posterior chamber (PC). Many studies have analyzed the outcomes of anterior chamber or PC implantation and the results indicate that PC may be the most suitable anatomical location, especially since this technique allows more flexibility to manage unpredictable intraoperative complications<sup>[2]</sup>. Currently, the most prevalent surgical techniques include transscleral fixation, suture-less scleral tunnel, and irisfixated IOLs<sup>[3]</sup>. The suture-less technique may present with complications such as hypotony, haptic slippage, and optichaptic junction disconnection<sup>[4-6]</sup>. Transscleral fixation has been commonly used in implanting IOLs that have limited capsular supporters or as a treatment option for dislocated PC-IOL. Multiple studies have reported on the significant advantages in terms of prevention of various complications in transscleral fixated PC-IOLs over other implantation techniques, including pupillary block glaucoma, damage to the iris or cornea, pseudophakodonesis, hyphemia, uveitis, and IOL dislocation<sup>[7-8]</sup>. However, a common complication in transscleral fixation is postoperative tilt and decentration of PC-IOLs. Moreover, several conditions including macular edema, elevated intraocular pressure (IOP), and suture erosion may lead to breaking nurture knots, subsequently causing IOL dislocation<sup>[9-10]</sup>.

Nonetheless, the technique of transscleral suture fixation is a

versatile surgical approach that finds its application not only in the transscleral fixation of PC-IOLs but also in a plethora of other clinical situations, including the fixation of capsular tension rings or segments, artificial iris prostheses, and the repositioning of in-the-bag or out-of-the-bag dislocated IOLs<sup>[11-16]</sup>. The scleral bed under the scleral flap or the scleral pocket/ groove is where most commonly used sutures are tied during surgical procedures. Furthermore, transscleral sutures using PC-IOLs in the ciliary sulcus or ciliary body plane have been performed many years ago<sup>[17]</sup>.

Since the technique of transscleral suture fixation was first introduced more than three decades ago by Malbran *et al*<sup>[18]</sup>, many surgeons have made various modifications to surgical procedures and materials to improve the procedure in different ways<sup>[18-20]</sup>. However, the most superior combination of materials and surgical technique has not been identified yet. The optimal technique for transscleral fixation should be quick and easy, not invasive, effective, and safe. Additionally, it should also provide opportunities for uncomplicated management of potential surgical complications. Zhao *et al*<sup>[21]</sup> described a suture technique for transscleral fixation based on the foundation of a buckle-slide device, which provided reliable suture stability and easy adjustments in optimizing IOL placement. Mete et al<sup>[22]</sup> proposed a novel "knot ball scleral fixation technique" as an effective alternative technique, which has the advantages of simplicity, quickness, and minimal invasiveness. Moreover, we reported a technique regarding a four-haptics PC-IOL with a single suture in 2020, which simplifies the procedure while reducing the overall surgical time significantly as well as minimizing the complexity and complications<sup>[23]</sup>.

Apart from the surgery technique, other factors also contribute greatly to the optical performance and clinical outcomes postoperatively, such as positioning and haptic design of the IOL. The most common designs are different in shape and are categorized as plate-haptic or open-loop IOLs (C-loop, J-loop, and L-loop)<sup>[24]</sup>. The open-loop design is the most widely applied and studies have indicated they may have better performance than plate-like haptic IOLs<sup>[25-27]</sup>. However, the overall amount of research on open-loop IOLs are limited but studies that have been published mainly involve the C-loop designs. Therefore, here we present a novel approach for flapless single-knot suture transscleral fixation of C-loop PC-IOLs and compare patients' results with those of the four-haptics PC-IOL technique.

#### SUBJECTS AND METHODS

**Ethical Approval** This study adhered to the principles of the Declaration of Helsinki and was granted approval by the Institutional Review Board of the Gongli Hospital of Pudong New Area in Shanghai (approval number: 2022-N- 30). Informed consent forms were collected from all patients enrolled in this study.

Patient Selection A retrospective study design was adopted for this study. Sixteen eyes of 16 patients who received transscleral C-loop IOL implantation through the flapless oneknot suture technique in a public tertiary general hospital between July 2018 and October 2020 were included. Each patient who participated in this study was followed up for a minimum of 17mo after the surgery. Their clinical data was compared with 15 patients who underwent transscleral fourhaptics PC-IOL implantation through the flapless one-knot suture technique between February 2017 and December 2019 and were followed up for more than 18mo. The following inclusion criteria were applied: inadequate capsule support due to trauma, vitrectomy, or cataract surgery as main reasons for surgery and complete medical records with followup. The exclusion criteria included a history of open globe injury, preoperative inflammatory conditions (i.e., keratitis, conjunctivitis, uveitis, and endophthalmitis), preoperative severe ocular diseases (i.e., glaucoma, corneal opacity, retinal detachment etc.), and incomplete medical records without follow-up data.

**Clinical Data** Each patient's medical records were reviewed to collect relevant clinical data, including: age, gender, duration of follow-up, efficacy, pre- and post-operative uncorrected visual acuity (UCVA) and best-corrected visual acuity (BCVA), postoperative mean sphere and mean cylinder, operative time, and most common complications.

**Surgical Technique C-loop Posterior Chamber Intraocular Lens** The surgeries in this study were all conducted by the same chief surgeon, who has over a decade of experience in cataract surgery and has performed more than 30 000 cataract operations. The C-loop foldable PC-IOL (Tecnis ZCB00, Johnson and Johnson vision, USA) was used for implantation in the eyes of patients. The IOL used in this technique had a 6.0 mm optic and a total length of maximum 13 mm, and was fixated with one 10-0 polypropylene suture. The surgical method is described below and can be viewed as supplemental material (Supplement online Video 1).

During the procedure, retrobulbar anesthesia was administered to the patients, and the conjunctiva was cut from the corneal limbus in 2 to 4 and 8 to 10 o'clock direction; and ophthalmic visco-surgical device (OVD) was then injected into the anterior chamber to protect the corneal endothelium. A 10-0 polypropylene suture (with a straight needle and a curved needle on either end) was used. The curved needle was discarded and the straight needle was then pointed vertically in a downward direction to penetrate the sclera at the 8 o'clock position (Figure 1A). Next, we inserted the straight needle into the lumen of a 27-gauge hypodermic needle to externalize

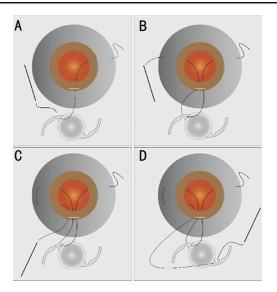

Figure 1 Surgical technique C-loop PC-IOL A: A double-armed 10-0 polypropylene suture was used with a straight needle and a curved needle on either end and the curved needle was cut from the suture. Next, the straight needle was pointed vertically downward to puncture the full thickness of the sclera at the 8:00 o'clock position. B: The straight needle was placed into the lumen of a 27-gauge hypodermic needle to externalize the suture, and then the needle was removed from the eye through the main incision. C: The PC-IOL was positioned horizontally outside the eyeball, and a puncture was made with the suture through the middle of the left C-loop's root from top to bottom, followed by making the suture above the IOL optic horizontally. D: Another paracentesis was made at the 4 o'clock position using a 27-gauge hypodermic needle. The straight needle was inserted into the eye via the main incision, and then it was externalized by placing it into the lumen of the 27-gauge needle. Then the 27-gauge needle was retracted and the straight needle was first grasped with the suture, pulled through the sclera, and lastly out of the eye at the 4 o'clock position. PC: Posterior chamber; IOP: Intraocular lens.

the suture, which was subsequently removed through the main incision (Figure 1B). Next, the left C-loop's root was punctured with the suture from top to bottom after positioning the PC-IOL horizontally outside the eyeball, followed by making a horizontal suture over the optic of IOL (Figure 1C). Another paracentesis was made at the 4 o'clock position with a 27-gauge hypodermic needle. The straight needle was inserted into the eye *via* the main incision and externalized by placing it into the lumen of the 27-gauge needle. After retracting the 27-gauge needle, we used the suture to grasped the straight needle to pulled it through the sclera, and then pulled it out of the eye at the 4 o'clock position (Figure 1D).

The same straight needle was used to perform a vertical puncture going through the sclera at the 2 o'clock position, which was docked into a 27-gauge needle and externalized through the main incision (Figure 2A). Another puncture was made by the straight needle *via* the middle of the right

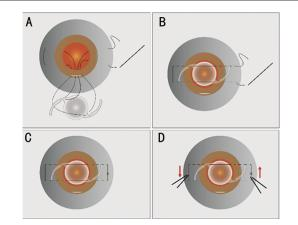

Figure 2 Surgical technique C-loop PC-IOL A: A vertical puncture was made through the sclera at the 2 o'clock position using the same straight needle, which was docked into a 27-gauge needle and externalized through the main incision using the same method. B: Another puncture was made by the straight needle with the suture via the middle of the right C-loop's root through the top down. The suture was then positioned horizontally above the IOL optic. C: Next, the two paracentral sutures were localized anterior to the IOL horizontally, and the distance between upper and lower puncture points on the haptic was 4 mm in the vertical direction. The docking method was applied again to withdraw the same straight needle at the 10 o'clock position. D: A folding forceps was used to fold the IOL first, then it was inserted, and unfolded in the posterior chamber. The suture was looped out of the eye. While the two paracentral sutures were localized anterior to the IOL and posterior to the iris, the suture was tightened and adjusted to optimize centration of the IOL, followed by making a firm knot to tie the suture. PC: Posterior chamber; IOL: Intraocular lens.

C-loop's root through the top down. The suture was then positioned horizontally over the optic of IOL (Figure 2B). These two paracentral sutures were positioned anterior to the IOL horizontally, leaving a 4 mm vertical distance between upper and lower puncture points. The docking method was applied again to withdraw that straight needle at the 10 o'clock position (Figure 2C). Each puncture was made 4.0 mm apart and 3.0 mm to limbus. With help of folding forceps, the IOL was folded first and then it was inserted and unfolded in the PC. The suture was looped out of the eye. While the two paracentral sutures were positioned in front of the IOL and behind the iris, the suture was tightened and fine-tuned to achieve optimal IOL centration, followed by making a firm knot to tie the suture (Figure 2D). The IOL position was verified again and the single knot was buried in sclera. The wound was hydrated after the OVD was aspirated. The conjunctiva was repositioned and closed after confirming there was no leakage from the wound.

Surgical Technique Four-haptics Posterior Chamber Intraocular Lens A simplified technique was used in which a foldable PC-IOL (Akreos MI60, Bausch & Lomb, USA) was implanted with a stable four-point transscleral fixation, as described previously<sup>[23]</sup>. In brief, we embedded a one-piece foldable PC-IOL into patient's eye and fixated it by using a single 10-0 polypropylene suture. This particular type of IOL has a 6.0 mm optic and an overall length of maximum 10.7 mm. Despite of the four haptics, there is no closed-loop eyelet on distal end of the haptic.

Statistical Analysis Before performing statistical analysis, we modified pre- and post-operative UCVA and BCVA data to logarithm of the minimum angle of resolution (logMAR). Statistical analysis was conducted with SPSS software (version 24.0, IBM, SPSS Inc., Chicago, IL, USA). Student's *t* test was carried out to compare the demographical statistics and visual outcomes between the two groups of patients, either before or after the surgery. Chi-square test was conducted to analyze the statistical difference in the occurrence of postoperative complications. All data are reported in the format of mean±standard deviation, statistical significance was determined with *P*-value of <0.05.

#### RESULTS

Demographic data of all patients enrolled in current study are summarized in Table 1. There is no significant difference regarding age, gender, follow-up time, axial length, or IOP before surgery (P>0.05).

Patients (n=16) with C-loop IOL implantation using the flapless one-knot suture technique consisted of 11 males and 5 females, the average age for this group was  $58.3\pm10.1y$  (42-76y), and follow-up time was  $17.2\pm3.9$ mo (range 12-22mo). The mean of BCVA of C-Loop IOLs group before surgery was  $0.66\pm0.46$ , which improved to  $0.40\pm0.23$  at the end of the follow-up period (P<0.0001). Their clinical outcomes after surgery were compared with those in the four-haptics PC-IOLs group.

The postoperative outcomes of patients from both groups are summarized in Table 2. The mean postoperative BCVAs (logMAR) were 0.40±0.23 and 0.42±0.32 in the C-loop IOLs group and the four-haptics PC-IOLs group, respectively. In the C-loop IOLs group, there was statistical difference between the preoperative and the postoperative UCVA (logMAR, (1.20±0.50 vs 0.57±0.32, P=0.0003). There was no statistical difference between the preoperative and the postoperative BCVA (logMAR, 0.66±0.46 vs 0.40±0.23, P=0.056). In addition, the mean sphere in the C-Loop IOLs group was -0.84±1.25 diopters, while it was -0.44±2.03 diopters in the four-haptics PC-IOLs group. The mean cylinder (postoperative) was reduced in the C-loop IOLs group when compared to four-haptics PC-IOLs group (-1.26±0.68 vs -1.80±1.78 diopters; P=0.30), although there no statistical significance was indicated. Moreover, the C-loop IOL surgery required

#### Table 1 Demographic characteristics of patients

01		•	
Parameters	C-loop IOL	Four-haptics IOL	Р
No. of patients (eyes)	16	15	
Age (y)	58.3±10.1	52.1±21.0	0.30
Gender (male/female)	11/5	8/7	0.42
Mean follow-up (mo)	17.2±3.9	18.1±4.1	0.54
Eye (left/right)	7/9	8/7	0.57
Axial length (mm)	26.66±1.88	25.05±2.11	0.08
IOP (mm Hg)	12.07±3.31	13.15±2.76	0.19

IOL: Intraocular lenses; IOP: Intraocular pressure.

Table 2 Visual outcomes following transscleral fixation of IOL

	0		
Parameters	C-loop IOL	Four-haptics IOL	Р
Preoperative UCVA (logMAR)	1.20±0.50	1.41±0.52	0.26
Preoperative BCVA (logMAR)	0.66±0.46	0.73±0.50	0.72
Postoperative UCVA (logMAR)	0.57±0.32	0.68±0.41	0.44
Postoperative BCVA (logMAR)	0.40±0.23	0.42±0.32	0.87
Postoperative mean sphere (D)	-0.84±1.25	-0.44±2.03	0.51
Postoperative mean cylinder (D)	-1.26±0.68	-1.80±1.78	0.30
Operation time (min)	24.1±1.83	31.3±4.47	< 0.0001

IOL: Intraocular lenses; UCVA: Uncorrected visual acuity; BCVA: Bestcorrected visual acuity; logMAR: Logarithm of the minimum angle of resolution.

<b>Table 3 Complications</b>	after transscleral	fixation of IOL
------------------------------	--------------------	-----------------

Parameters	C-loop IOL	Four-haptics IOL
Optic capture	0/16	0/15
IOL decentration (>1 mm)	0/16	0/15
IOL dislocation	0/16	0/15
Cystoid macular edema	0/16	1/15 (6.67%)
Temporary IOP elevation	0/16	2/15 (13.3%)
Temporary low IOP	1/16 (6.25%)	0/15
Secondary glaucoma	0/16	0/15
Vitreous hemorrhage	0/16	0/15
Hyphemia	1/16 (6.25%)	0/15
Retinal detachment	0/16	0/15
Total	2/16 (12.5%)	3/15 (20.0%) <sup>a</sup>

IOL: Intraocular lenses; IOP: Intraocular pressure. <sup>a</sup>No statistical difference between C-loop IOL and Four-haptics IOL (*P*=0.65).

substantially less time to perform in comparison to the fourhaptics PC-IOL method, with mean operation times of 24.1 $\pm$ 1.83min and 31.3 $\pm$ 4.47min (*P*<0.0001), respectively. In terms of safety outcomes, there were fewer cases of surgical complications in the C-loop IOLs group, although it was not statistically different (Table 3).

All patients exhibited improved visual acuity without noticeable difference between the two groups. No optic capture, IOL dislocation or decentration, suture exposure, or cystoid macular edema was observed in the C-loop IOLs group (Figure 3). Only one patient manifested moderate hyphema and one patient of the C-loop IOLs group showed temporary low IOP. In contrast, temporary IOP elevation occurred in two cases (13.3%) after the four-haptics PC-IOL surgery, however

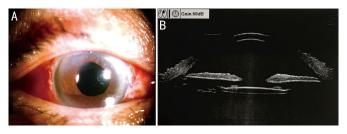

**Figure 3 The IOL was stable and centered in all patients after surgery** A: Two days after surgery; B: Twenty-four months after surgery. IOL: Intraocular lens.

they were properly treated with temporary antiglaucoma topical medication, and the IOP values of all patients at the final follow-up visit were within normal range. In the fourhaptics PC-IOLs group, 1 patient had cystoid macular edema within one month after surgery.

#### DISCUSSION

Parker and Price<sup>[19]</sup> have previously reported the technique of suturing the PC-IOL to the iris *via* creating a limbal incision. We previously described a technique of four-haptics PC-IOL using a single suture in 2020<sup>[23]</sup>, however, this type of IOL is not common in many hospitals. Subsequently, we discovered that the C-loop IOLs are increasingly being used in the clinic, given its stability and centration have proven to be superior to that of other plate, angulated, or multipiece, designs<sup>[25,28]</sup>. Nowadays many types of IOLs are used in transscleral fixation, but the C-loop IOL has never been reported<sup>[29]</sup>. We used this simplified novel flapless one-knot suture technique in transscleral fixation with C-loop IOLs instead of four-haptics PC-IOLs for the first time, and we compared these techniques by evaluating the visual outcomes and postoperative complications.

These results indicated that all patients exhibited improved visual acuity, yet we did not observe any significant change in postoperative BCVA and mean sphere between the two groups. When comparing to the four-haptics PC-IOLs group, the postoperative mean cylinder was reduced in the C-loop IOLs group, although the difference was not significant. During the followup period, we did not observe any optic capture, decentration, or IOL dislocation in the C-loop IOLs group. Furthermore, no statistical difference in postoperative complications was detected between these two groups. More importantly, we did not detect any serious suture-related complications, including macular edema or vitreous hemorrhage.

The C-loop IOLs were neutral and stable in the eyes of all patients undergoing the surgery, and there were no serious postoperative complications. However, previous studies have shown different results on the stability of C-loop haptic IOLs. For instance, Prinz *et al*<sup>[30]</sup> reported similar stability between C-loop IOLs and plate-haptic IOLs. Whereas Kim *et al*<sup>[31]</sup> demonstrated greater long-term stability with plate-haptic IOLs.

Taking Zhu *et al*'s<sup>[32]</sup> study into account, these differences in stability may be correlated to axial length, as the C-loop IOL seemed to be less stable in patients with greater axial length and those with myopia in particular. Therefore, C-loop IOLs may not be the most suitable choice for patients with (high) myopia.

Since our method has only two points on the IOL and the two-point fixation is simpler than the four-point one, it could explain the finding of the C-loop IOLs technique taking statistically significant less time than the four-haptics PC-IOLs method. Our finding is consistent with other studies which also reported increased surgical time with the four-point suture fixation as a result of increased technical complexity<sup>[33-34]</sup>.

There are several additional advantages to the introduced C-loop IOL technique. Our approach does not require any scleral flap to be created during surgery, and the suture supported by a large portion of sclera, minimizing occurrence of scleral dehiscence and potentially prevents endophthalmitis afterwards. Moreover, our approach requires only one knot which needs to be tied, which may decrease stimulation of the sclera and risk of endophthalmitis when comparing to other methods with more knots<sup>[35]</sup>. However, because of potential exposure and erosion, long-term follow-up may be needed for the single-knot approach<sup>[36]</sup>.

Nonetheless, prolonged follow-up duration of patients who received transscleral-fixated IOL implantation has shown favorable results in general, although it's also associated with specific postoperative complications. The ratio of complications may be influenced by parameters such as patient characteristics, the type of fixation technique, and the surgeon who performs it. As reported in literature, most complications are a direct result of suboptimal placement of the suture or the use of less durable suture materials during surgery<sup>[2]</sup>. We used 10-0 polypropylene sutures in the surgeries, however, this type of suture has become less popular as multiple studies have reported on its tendency to degrade and break leading to the potential risk of IOL subluxation and dislocation<sup>[37]</sup>. This complication has the tendency to occur slowly many years after IOL implantation. Among a cohort of 78 cases, Lockington et al<sup>[38]</sup> reported a single instance of IOL dislocation due to spontaneous breakage of 10-0 polypropylene suture 52mo after the surgery. Another retrospective study analyzed 63 eyes with scleral-fixated IOL implantation using 10-0 polypropylene, the results showed that two eyes developed suture breakage resulting in IOL dislocation at 15 and 54mo postoperatively<sup>[39]</sup>. The reported complications have prompted the increased usage of 8-0 polypropylene or 9-0 polypropylene (with greater tensile strength than 10-0 counterparts). However, longterm outcomes for these materials are yet to be determined. Indeed, the application of 8-0 polypropylene suture to implant

a foldable IOL *via* four-point scleral fixation technique was first reported by John *et al*<sup>[40]</sup>, and there was no subluxation of dislocation one-year after surgery. Similarly, our approach did not show signs of complications related to suture breakage and subsequent dislocation, which may be related to the relatively limited follow-up period. In future surgeries we should consider using the 8-0 or 9-0 polypropylene suture combined with the described technique and observe the outcomes with a longer follow-up period.

This study has several limitations that should be addressed. The retrospective study design resulted in only selecting patients with existing data on visual outcomes and complications, which may have introduced selection bias. Second, the lack of parameters for anterior segment OCT and postoperative anterior chamber depth assessment may result in a lack of sufficient evidence for the advantage of C-loop IOL stability. Moreover, due to the potential risk of exposure and erosion associated with this single node technique, the follow-up time in this study was relatively limited, averaging 17.2±3.9mo, which may result in unreported late sutureassociated complications. Lastly, the sample size was limited. Further research with a larger sample size, more sufficient data parameters and prolonged follow-up time is necessary to continue to elucidate the clinical efficacy and outcomes of the flapless one-knot suture technique for transscleral fixation of C-loop IOLs. In addition, in the following research, IOLs with different optical surface diameters can be selected for suspension surgery according to the preoperative pupil size and the degree of iris damage.

In conclusion, the novel flapless one-knot suture approach for transscleral fixation of C-loop IOLs presents a potential clinical application to implant IOL in patients with deficient capsular support. This technique offers several advantages, including simplicity, reliability, and stability.

#### ACKNOWLEDGEMENTS

**Authors' contributions:** Long QQ collected data, analyzed the statistics, and wrote the first draft. Li BJ revised it critically for important intellectual content and acquired funding. All authors approved the final version.

**Foundation:** Supported by the Gongli Hospital of Pudong New Area, Shanghai (No.2017YQNJJ-13).

# Conflicts of Interest: Long QQ, None; Li BJ, None. REFERENCES

- 1 Férnandez-Buenaga R, Alió J. Intraocular lens explantation after cataract surgery: indications, results, and explantation techniques. *Asia Pac J Ophthalmol* 2017;6:372-380.
- 2 Stem MS, Todorich B, Woodward MA, Hsu J, Wolfe JD. Scleral-fixated intraocular lenses: past and present. *J Vitreoretin Dis* 2017;1(2):144-152.
- 3 Nudleman E, Yonekawa Y, Prenner J. Sutureless transscleral fixation of secondary intraocular lenses. *Curr Opin Ophthalmol* 2018;29:210-216.

- 4 Seknazi D, Colantuono D, Tahiri R, Amoroso F, Miere A, Souied EH. Secondary sutureless posterior chamber lens implantation with two specifically designed IOLs: iris claw lens versus sutureless trans-scleral plugs fixated lens. J Clin Med 2021;10(10):2216.
- 5 Smiddy WE, Sawusch MR, O'Brien TP, Scott DR, Huang SS. Implantation of scleral-fixated posterior chamber intraocular lenses. J Cataract Refract Surg 1990;16(6):691-696.
- 6 Sindal MD, Nakhwa CP, Sengupta S. Comparison of sutured versus sutureless scleral-fixated intraocular lenses. J Cataract Refract Surg 2016;42(1):27-34.
- 7 Tsatsos M, Vartsakis G, Athanasiadis I, Moschos M, Jacob S. Intraocular lens implantation in the absence of capsular support: scleral fixation. *Eye* (*Lond*) 2022;36(9):1721-1723.
- 8 McAllister AS, Hirst LW. Visual outcomes and complications of scleralfixated posterior chamber intraocular lenses. J Cataract Refract Surg 2011;37(7):1263-1269.
- 9 Mizuno Y, Sugimoto Y. A comparative study of transscleral suturefixated and scleral-fixated intraocular lens implantation. *Int Ophthalmol* 2019;39(4):839-845.
- 10 Atik BK, Altan C, Agca A, Kirmaci A, Yildirim Y, Genc S, Taskapili M. The effect of intraocular lens tilt on visual outcomes in scleral-fixated intraocular lens implantation. *Int Ophthalmol* 2020;40(3):717-724.
- 11 Lewis JS. Ab externo sulcus fixation. *Ophthalmic Surg* 1991; 22(11):692-695.
- 12 Lewis JS. Sulcus fixation without flaps. *Ophthalmology* 1993; 100(9):1346-1350.
- 13 Smiddy WE. Modification of scleral suture fixation technique for dislocated posterior chamber intraocular lens implants. *Arch Ophthalmol* 1998;116(7):967.
- 14 Hoffman RS, Fine IH, Packer M. Scleral fixation without conjunctival dissection. J Cataract Refract Surg 2006;32(11):1907-1912.
- 15 Gimbel HV, Condon GP, Kohnen T, Olson RJ, Halkiadakis I. Late in-the-bag intraocular lens dislocation: incidence, prevention, and management. J Cataract Refract Surg 2005;31(11):2193-2204.
- 16 Zhang JJ, Tian JY, Sun XL, Yuan GQ. Closed continuous-loop suture: a novel surgical technique for transscleral fixation of intraocular lenses. *Retina* 2022;42(11):2221-2224.
- 17 Lee J, Jang JY, Ji YS. Simple transscleral fixation of IOL technique without tying up haptics. *Int J Ophthalmol* 2020;13(7):1152-1155.
- 18 Malbran ES, Malbran E Jr, Negri I. Lens guide suture for transport and fixation in secondary IOL implantation after intracapsular extraction. *Int Ophthalmol* 1986;9(2):151-160.
- 19 Parker DS, Price FW. Suture fixation of a posterior chamber intraocular lens in anticoagulated patients. J Cataract Refract Surg 2003;29(5):949-954.
- 20 Mahmood AH, Aljodaie MK, Alsaati AF. Four-flanged prolene fixation for a toric trifocal intraocular lens of the double C-Loop design in an eye with severe capsular phimosis. *Am J Ophthalmol Case Rep* 2021; 21:101000.
- 21 Zhao PQ, Ou ZM, Zhang Q, Jin HY. Adjustable buckle-slide suture: a

novel surgical technique for transscleral fixation of intraocular lenses. *Retina* 2019;39(Suppl 1):S24-S29.

- 22 Mete A, Kimyon S, Saygılı O, Koçluk Y, Kaçarlar IY, Güngör K, Temizer M. A new surgical technique for scleral fixation using a knot ball for scleral-fixated intraocular lenses: impact on clinical outcomes. *Arq Bras Oftalmol* 2018;81(4):302-309.
- 23 Li BJ, Zhang YJ, Gao XW. Simple technique for transscleral fixation of a foldable posterior chamber intraocular lens using a single suture. J Invest Surg 2020;33(5):446-452.
- 24 Cabeza-Gil I, Pérez-Gracia J, Remón L, Calvo B. Effect of haptic geometry in C-loop intraocular lenses on optical quality. *J Mech Behav Biomed Mater* 2021;114:104165.
- 25 Cabeza-Gil I, Remón L, Calvo B. Systematic study on the biomechanical stability of C-loop intraocular lenses: approach to an optimal design of the haptics. *Ann Biomed Eng* 2020;48(4):1127-1136.
- 26 Chang DF. Comparative rotational stability of single-piece open-loop acrylic and plate-haptic silicone toric intraocular lenses. J Cataract Refract Surg 2008;34(11):1842-1847.
- 27 Chua WH, Yuen LH, Chua J, Teh G, Hill WE. Matched comparison of rotational stability of 1-piece acrylic and plate-haptic silicone toric intraocular lenses in Asian eyes. *J Cataract Refract Surg* 2012; 38(4):620-624.
- 28 Beşek NK, Alagoz N, Gumus G, Yildiz BK, Kirgiz A, Yildirim Y, Agca A. Long-term results of aphakia management by scleral fixation intraocular lens placement with knotless transscleral Z-suture method. *Int Ophthalmol* 2020;40(6):1449-1454.
- 29 Jürgens I, Rey A. Simple technique to treat pupillary captureafter transscleral fixation ofintraocular lens. J Cataract Refract Surg 2015;41(1):14-17.
- 30 Prinz A, Neumayer T, Buehl W, Vock L, Menapace R, Findl O, Georgopoulos M. Rotational stability and posterior capsule opacification of a plate-haptic and an open-loop-haptic intraocular lens. J Cataract Refract Surg 2011;37(2):251-257.

- 31 Kim YJ, Wee WR, Kim MK. Efficacy of 4-haptic bitoric intraocular lens implantation in Asian patients with cataract and astigmatism. *Korean J Ophthalmol* 2019;33(1):36.
- 32 Zhu XJ, Meng JQ, He WW, Rong XF, Lu Y. Comparison of the rotational stability between plate-haptic toric and C-loop haptic toric IOLs in myopic eyes. *J Cataract Refract Surg* 2020;46(10):1353-1359.
- 33 Kalevar A, Dollin M, Gupta RR. Opacification of scleral-sutured akreos ao60 intraocular lens after vitrectomy with gas tamponade: case series. *Retin Cases Brief Rep* 2020;14(2):174-177.
- 34 Zyablitskaya M, Hong E, Chen RWS, Chang S, Suh LH. Outcomes of four-point suture fixated and two-point sutureless posterior chamber IOLs combined with pars plana vitrectomy. *BMC Ophthalmol* 2022;22(1):57.
- 35 Yilmaz S, Mavi Yildiz A, Avci R. A comparative study of knotless versus knotted transscleral suture-fixated intraocular lens implantation. *Indian J Ophthalmol* 2022;70(1):131-137.
- 36 Buckley EG. Safety of transscleral-sutured intraocular lenses in children. JAAPOS 2008;12(5):431-439.
- 37 Chen SJ, Yuan GQ, Zhu WH, Shan TH, Liu CL, Zhang JJ. 8-0 polypropylene suture looping and overhand knot: transconjunctival approach to four-point scleral fixation of an akreos adapt intraocular lens. *Retina* 2020.
- 38 Lockington D, Ali NQ, Al-Taie R, Patel DV, McGhee CNJ. Outcomes of scleral-sutured conventional and aniridia intraocular lens implantation performed in a university hospital setting. J Cataract Refract Surg 2014;40(4):609-617.
- 39 Bading G, Hillenkamp J, Sachs HG, Gabel VP, Framme C. Long-term safety and functional outcome of combined pars Plana vitrectomy and scleral-fixated sutured posterior chamber lens implantation. *Am J Ophthalmol* 2007;144(3):371-377.e1.
- 40 John T, Tighe S, Hashem O, Sheha H. New use of 8-0 polypropylene suture for four-point scleral fixation of secondary intraocular lenses. J Cataract Refract Surg 2018;44(12):1421-1425.