Clinical Research

Assessing microcatheter-assisted 360-degree trabeculotomy combined with trabeculectomy for refractory glaucoma: 1-year results

Jia-Yin Qin¹, Yan Liu², Tao Wang²

¹Department of Ophthalmology, Peking University International Hospital, Beijing 102206, China

²Beijing Key Laboratory of Ophthalmology and Visual Science, Beijing Tongren Eye Center, Beijing Tongren Hospital, Capital Medical University, Beijing 100730, China **Co-first authors:** Jia-Yin Qin and Yan Liu

Correspondence to: Tao Wang. Beijing Key Laboratory of Ophthalmology and Visual Science, Beijing Tongren Eye Center, Beijing Tongren Hospital, Capital Medical University, Beijing 100730, China. stevenwa@126.com

Received: 2024-02-29 Accepted: 2024-04-28

Abstract

AIM: To evaluate the efficacy and safety of microcatheterassisted 360-degree trabeculotomy combined with trabeculectomy (MATT-Trab) for treating refractory glaucoma.
METHODS: Patients with refractory glaucoma who underwent MATT-Trab were retrospectively examined. Efficacy indicators for research statistics included the intraocular pressure (IOP) level, degree of decrease, changes in medication dosage, and success rate. Safety indicators included the best-corrected visual acuity and incidence of complications.

• RESULTS: This study comprised 31 patients, including 11 males and 20 females, with ages ranging from 8mo to 67y (mean age: 29.40±22.10y). The average postoperative IOP at 1d, 1wk, 1mo, 3mo, 6mo, 1y, and the last followup was significantly lower than the average preoperative IOP (31.33±9.24 mm Hg, P<0.05). The average number of postoperative medications at 1y was 0.48±1.51, which was significantly reduced compared to that used preoperatively (3.77±0.99, P=0.00). The absolute and gualified success rates were 45.16% and 83.87%, respectively. Visual acuity exhibited no statistically significant difference between the postoperative and preoperative follow-up time points, except for the first day after surgery. The most common postoperative complications were anterior chamber hemorrhage (25 cases, 86.21%) and high IOP (10 cases, 34.48%).

• **CONCLUSION:** Our results indicate that MATT-Trab is effective and safe for treating refractory glaucoma.

• **KEYWORDS:** glaucoma; refractory glaucoma; trabeculotomy; trabeculectomy; microcatheter **DOI:10.18240/ijo.2025.01.11**

Citation: Qin JY, Liu Y, Wang T. Assessing microcatheter-assisted 360-degree trabeculotomy combined with trabeculectomy for refractory glaucoma: 1-year results. *Int J Ophthalmol* 2025;18(1):94-102

INTRODUCTION

↑ laucoma is a progressive optic neuropathy characterized **G** by optic nerve damage and visual field defects caused by increased intraocular pressure (IOP)^[1]. It is the main cause of irreversible blindness worldwide, affecting over 70 million people, with 10% experiencing blindness in both eyes^[2]. Refractory glaucoma is diagnosed when conventional interventions, such as anti-glaucoma drugs, anti-glaucoma surgery, or laser treatment, prove ineffective, leading to the progression of visual field and optic nerve defects^[3]. Clinically, it mainly includes neovascular glaucoma, pediatric glaucoma, secondary glaucoma caused by inflammation, and secondary glaucoma caused by trauma. Current glaucoma treatment focuses on reducing IOP, which remains the only proven method to effectively halt the progression of visual field damage^[4-5]. Among the numerous glaucoma surgeries, trabeculectomy is the most traditional and widely applicable surgical method. It effectively reduces IOP in the short-term post-surgery. However, due to the body's inherent capacity for post-traumatic repair, postoperative scarring of the filter vesicles can occur, leading to blockage of filtration channels and surgical failure^[6]. This situation is more pronounced in refractory glaucoma due to the complex etiology, which can promote the proliferation of fibroblasts and the synthesis of extracellular matrix components, ultimately leading to the failure of filtration surgery^[7].

According to a survey conducted by the American Glaucoma Association, minimally invasive glaucoma surgery has emerged as a recent alternative for treating glaucoma^[8-10].

In illumination microcatheter-assisted trabeculotomy, the microcatheter facilitates direct and continuous observation of Schlemm's canal, enabling the safe and complete execution of circumferential trabeculotomy while reducing conjunctival damage without reliance on filter blebs^[11-13]. In primary open angle glaucoma, the area with the highest resistance to aqueous humor outflow is the tissue adjacent to the inner wall of Schlemm's canal^[14]. The pathogenesis of trabecular meshwork degeneration is also observed in certain secondary glaucoma, such as steroid-induced glaucoma and Posner-Schlossman syndrome, making them suitable for trabeculotomy. However, Rosenquist *et al*^[15] showed that even after trabeculotomy</sup>in laboratory models, 50% of outflow resistance persists. Therefore, for patients with refractory glaucoma, combining trabeculectomy to enhance the external filtering function with trabeculotomy to enhance the internal filtering function has become the preferred surgical method to compensate for each individual method's shortcomings. This study aimed to evaluate the efficacy and safety of microcatheter-assisted 360-degree trabeculotomy combined with trabeculectomy (MATT-Trab) for the treatment of refractory glaucoma.

PARTICIPANTS AND METHODS

Ethical Approval The data review was performed in compliance with the Declaration of Helsinki, and each patient provided written informed consent. This study was approved by the Ethics Committee of Beijing Tongren Hospital (No. TREC2015-XJS04).

Participants We retrospectively examined patients with refractory glaucoma who underwent MATT-Trab performed by an experienced doctor at Beijing Tongren Hospital from November 2020 to July 2022. In cases where only one eye underwent surgery, that eye was selected for grouping. If both eyes underwent surgery, one eye was randomly selected for grouping by flipping a coin.

Inclusion Criteria The inclusion criteria were as follows: 1) MATT-Trab in our hospital; 2) diagnosis consistent with refractory glaucoma, including congenital glaucoma, secondary glaucoma, primary open angle glaucoma, and primary angleclosure glaucoma, with uncontrolled IOP after anti-glaucoma surgery^[16]; 3) complete follow-up data.

Exclusion Criteria The exclusion criteria were as follows: angle closure due to adhesions, neovascular glaucoma, active uveitis, history of eye surgery or trauma other than antiglaucoma surgery, history of severe heart and lung disease, advanced cancer, mental illness, treatment with anticoagulants, renal dialysis, use of oral medication that affects IOP, and pregnant women.

Surgical Procedure General anesthesia or subconjunctival injection (0.2 mL) of 2% lidocaine for local anesthesia was administered. A conjunctival flap was created based on

the fornix above the superior nasal or supratemporal area. Subsequently, a trapezoidal superficial scleral flap, measuring approximately 5 mm×4 mm and covering half of the sclera, was prepared. A sponge soaked in 0.4 mg/mL mitomycin C was placed under the conjunctival and scleral flaps for 3-4min, followed by thorough rinsing with a large amount of physiological saline. A 3 mm×3 mm triangular deep scleral flap was then created and dissected until the uveal tissue became visible. The anterior edge of the deep scleral flap crossed the outer wall of the Schlemm's canal, exposing its broken ends on both sides. An appropriate amount of viscoelastic agent was injected into the anterior chamber, and a microcatheter (iTrackTM 250A, iScience International, USA) was inserted through one side of the Schlemm's canal, running along its length. In some cases, a microcatheter protruded from the other end of the Schlemm's canal, allowing both ends to be pulled, completing a full-circumference trabeculectomy. A radial scleral incision was made at the obstructed area under the guidance of a flashing light at the tip of the microcatheter in cases where the microcatheter encountered resistance in scarred areas or other parts of previous surgeries, thereby preventing it from moving forward or causing it to be lost and enter the choroid or anterior chamber. The tip of the microcatheter was exposed and removed, and both ends were pulled to complete the subtotal incision of the trabecular meshwork. The deep scleral flap was sutured with 10-0 nylon thread. A 1.5 mm ×3 mm section of the trabecular tissue at the corneoscleral edge was removed, followed by peripheral iridectomy. The base of the iridectomy was made as wide as possible, ensuring full-layer penetration, with three ciliary processes visible. The two corners of the superficial sclera flap and both sides of the waist were fixed with 10-0 nylon sutures. After rinsing the anterior chamber to remove the viscoelastic agent and controlling bleeding from the lateral incision, the anterior chamber was reconstructed, and filtration function was evaluated. The conjunctiva was subsequently sutured with 10-0 nylon suture, and it was ensured that the IOP returned to normal levels. All surgeries were performed by the same experienced glaucoma surgeon (Wang T).

Observation Indicators Basic preoperative examinations, including the best-corrected visual acuity (logMAR), IOP (i-Care), visual field (Humphrey 750i Field Analyzer, Carl Zeiss Meditec, Oberkochen, Germany), cup-to-disc ratio, preoperative medication, and details of the surgical process, were recorded. Best corrected visual acuity (logMAR), IOP (i-Care), complications, medication, and success rates were recorded at 1d, 1wk, 1, 3, 6, 12mo, and the last follow-up after surgery. All assessments were carried out by experienced technicians. The efficacy indicators for research statistics included the IOP level and degree of decrease, changes in

medication dosage, and success rate. Safety indicators included the best-corrected visual acuity and incidence of complications. Success Rate The Advanced Glaucoma Intervention Study demonstrated that minimal progression occurs when IOP is maintained below 18 mm Hg^[17]. Therefore, we defined surgical success as a postoperative IOP less than or equal to 18 mm Hg, coupled with a decrease in IOP from baseline greater than or equal to 30%. If this criterion was met without the need for medication, it was considered as absolute success. If medication was needed, it was considered as qualified success. Similarly, if the postoperative IOP was less than or equal to 18 mm Hg but the reduction was less than 30%, it was considered qualified success. Surgical failure was identified in cases where there was no light perception after surgery and another surgery was needed to reduce the IOP or if there was postoperative low IOP (below 6 mm Hg). Patients lost to follow-up were excluded from the success or failure rate calculations.

Statistical Analysis The data for measured parameters in this study showed a normal distribution in the *W*-test and are presented as mean±standard deviation. The success rate and incidence of complications are expressed as a percentage. Paired *t*-tests were used to compare the best corrected visual acuity, IOP, and medication dosage before and after surgery. A *P*-value <0.05 was considered to indicate a statistically significant difference. IBM SPSS 24 software (Chicago, IL, USA) was used for all statistical analyses, and Prism 9.4.0 software (GraphPad Software, USA) was used to create the statistical charts.

RESULTS

Patient Demographic and Preoperative Data In total, 31 patients, including 11 males and 20 females, were included in this study. The age range of the patients was from 8mo to 67y (mean age: 29.40±22.10y). Among them, there were 13 cases diagnosed with primary open angle glaucoma, three cases with juvenile open angle glaucoma, 10 cases with primary congenital glaucoma, two cases with primary chronic angle-closure glaucoma, one case with pigmentary glaucoma, one case with Axenfeld-Rieger syndrome, and one case with Posner-Schlossman syndrome. The duration of illness ranged from 1mo to 24y (mean duration: 4.36±5.30y). After surgery, all the patients were followed up for more than 1y, with a maximum follow-up period of 26mo (mean followup period: 14.67±4.63mo). There were 14 initial surgeries and 17 multiple surgeries, with 13 patients undergoing trabeculectomy. Among them, three had undergone more than one needling surgery, one had undergone trabeculectomy combined with traditional trabeculotomy, one had undergone selective laser trabeculoplasty. Two patients with a diagnosis of primary angle-closure glaucoma, one of whom had undergone

Variable	Number				
Sex					
Male	11				
Female	20				
Age	8mo–67y (29.40±22.10y)				
Eye					
Right	13				
Left	18				
Diagnosis					
Primary open angle glaucoma	13				
Juvenile open angle glaucoma	3				
Primary congenital glaucoma	10				
Primary angle-closure glaucoma	2				
Pigmentary glaucoma	1				
Axenfeld-Rieger syndrome	1				
Posner-Schlossman syndrome	1				
Duration	4.36±5.30y (1mo-24y)				
Follow-up time (mo)	14.67±4.63 (6-26)				
No. of operations					
First	14				
Several	17				
Number of medications	3.77±0.99 (2–6)				
Best-corrected visual acuity (logMAR)					
≤2.0	13 (0.66±0.44)				
Counting finger	2				
Hand movement	7				
Light perception	4				
No light perception	1				
Unable to cooperate	4				
Highest IOP (mm Hg)	43.55±10.39 (27–60)				
Preop. IOP (mm Hg)	31.33±9.24 (16–50)				
Cup-to-disc ratio	0.92±0.14 (0.5-1.0)				

IOP: Intraocular pressure.

cataract phacoemulsification combined with intraocular lens implantation, goniosynechialysis, the other had undergone trabeculectomy combined with cataract phacoemulsification and intraocular lens implantation, goniosynechialysis. The complete trabecular meshwork can be seen under gonioscopy. The patient with Posner-Schlossman syndrome included in our study had a history of 5y and had trabeculectomy 4 years ago. Although there is still a history of several attacks after surgery, the IOP could be maintained normal through drugs and eyeball massage. Reoperation was performed during the inactive period since IOP was poorly controlled due to the scarring of the filtering bleb. The average preoperative medication number was 3.77±0.99. Before surgery, 13 cases had a visual acuity check, with a visual acuity of 0.66±0.44 (logMAR). In 14 cases, visual acuity was no higher than fingers at a distance of 10 cm. For four cases, a visual acuity check was not conducted. One patient diagnosed with juvenile open angle glaucoma was found to have no light perception in his left eye 2 years ago. The patient baseline data are shown in Table 1.

Int J Ophthalmol, Vol. 18, No. 1, Jan. 18, 2025 www.ijo.cn Tel: 8629-82245172 8629-82210956 Email: ijopress@163.com

Table 2 Mean IOP at baseline and follow-up					mean±SD
Time	IOP (mm Hg)	Amplitude reduction in IOP	Percentage reduction in pressure (%)	t	Р
Pre	31.33±9.24	-	-	-	-
1d post	21.67±12.67	9.66±18.13	30.83	2.967	0.006
1wk post	12.45±4.19	18.88±10.86	60.26	9.677	0.000
1mo post	14.29±4.00	17.04±10.34	54.39	9.178	0.000
3mo post	14.90±3.99	16.48±11.28	52.44	8.004	0.000
6mo post	15.91±4.12	15.47±10.09	49.22	8.397	0.000
12mo post	17.17±5.51	13.73±10.59	45.20	6.736	0.000
Last follow-up	16.78±4.54	14.59±10.18	46.44	7.855	0.000

IOP: Intraocular pressure; SD: Standard deviation.

Table 3 Changes in the postoperative success rate

Parameters	1d	1wk	1mo	3mo	6mo	12mo	Last follow-up
Absolute success number	16	24	23	21	19	14	13
Absolute success rate (%)	51.61	77.42	74.19	67.74	61.29	45.16	41.94
Qualified success number	20	27	28	27	28	26	26
Qualified success rate (%)	64.52	87.1	90.32	87.1	90.32	83.87	83.87
Failed number	11	4	3	4	3	5	5
Failed rate (%)	35.48	12.9	9.68	12.9	9.68	16.13	16.13

Changes in Intraocular Pressure The average preoperative IOP was 31.33±9.24 mm Hg. The average postoperative IOP at 1d, 1wk, 1, 3, 6mo, 1y, and the last follow-up was significantly lower than the preoperative IOP, and the difference was statistically significant (P < 0.05). However, on the first day after surgery, 10 cases (32.26%) had an IOP higher than 30 mm Hg due to anterior chamber hemorrhage. Seven cases had their IOP reduced to normal levels after anterior chamber puncture, use of local and systemic IOP-lowering drugs, and laser suture lysis (Table 2, Figures 1 and 2).

Changes in Medication Dosage The average number of medications used postoperatively was 0.48±1.51, which was significantly reduced compared to that used preoperatively (3.77±0.99, P=0.00). Twenty-six cases (83.87%) did not require IOP-lowering drugs, whereas five cases (16.13%) required pressure-lowering drugs. Among them, three cases diagnosed with primary congenital glaucoma required a local IOP-lowering drug 3mo after surgery, which maintained normal IOP thereafter. A patient diagnosed with juvenile open angle glaucoma was treated with two types of IOP-lowering drugs 1y after surgery, with the IOP remaining within the normal range. A patient diagnosed with Posner-Schlossman syndrome had normal IOP after 3mo of postoperative use of three local IOP-lowering drugs. A patient diagnosed with primary open angle glaucoma started medication 1mo after surgery, but despite using four local IOP-lowering drugs and consuming oral acetazolamide, the IOP was not wellcontrolled. This patient was scheduled for another surgical procedure (Figure 3).

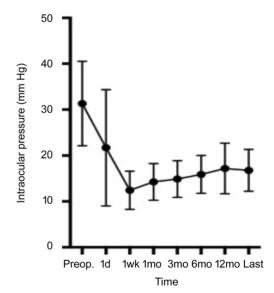

Figure 1 Mean intraocular pressure at baseline and follow-up.

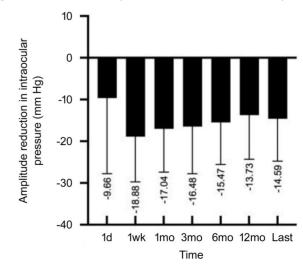

Figure 2 Mean amplitude reduction in intraocular pressure at follow-up.

Success Rate At 1y after surgery, the absolute success rate and qualified success rate were 45.16% and 83.87%, respectively. At the last follow-up, the absolute success rate and qualified success rate were 41.94% and 83.87%, respectively. The changes in postoperative success rate are shown in Table 3 and Figure 4.

Visual Changes The number of cases with improved, unchanged, and decreased visual acuity at 1d, 1wk, 1, 3, 6, and 12mo after surgery, as well as at the last follow-up, is recorded in Table 4. During the 1-year follow-up after surgery, with the exception of four cases where vision checks were not performed, 11 cases (40.74%) experienced improved vision, 10 cases (37.04%) had unchanged vision, and six cases (22.22%) had decreased vision. Among the 13 patients with visual acuity better than 2.0 (logMAR visual acuity chart), there was no statistically significant difference in visual acuity between postoperative and preoperative follow-up time points, except for the first day after surgery. The highest number of cases with decreased vision was observed on the first day after surgery (Table 4 and Figure 5).

Complications The most common postoperative complication was anterior chamber hemorrhage. On the first day after surgery, 25 cases (86.21%) experienced varying degrees of anterior chamber hemorrhage, all of which resolved within 3d to 2wk. Postoperative high IOP was observed in 10 cases (34.48%), all occurring on the first day after surgery due to anterior chamber hemorrhage. Among them, seven cases (24.13%) had stable IOP after early anterior chamber puncture, systemic IOP-lowering drugs, and laser suture lysis. The remaining three cases had persistently high IOP, requiring reoperation. Five cases (17.24%) presented with strong filtration and a shallow anterior chamber, which improved after compression bandaging and enhanced pupil dilation. Severe postoperative inflammatory reactions occurred in two cases (6.90%), and these were relieved with oral and local administration of glucocorticoids. No serious complications, such as low IOP macular degeneration or choroidal detachment, were reported.

DISCUSSION

The effectiveness of filtration surgery in reducing IOP has been widely established, with success rates ranging from 70% to 90% in most cases. However, managing refractory glaucoma remains a challenge in clinical practice. The establishment of effective filtration channels is hindered by fibrous proliferation in the filtering bleb area, leading to an increased risk of surgical failure. All patients included in our study had refractory glaucoma, and most had experienced one or more surgical failures. We used MATT-Trab to treat refractory glaucoma. The transient increase in IOP observed on the first day after surgery was alleviated, and at the 1-year follow-up, the average IOP

98

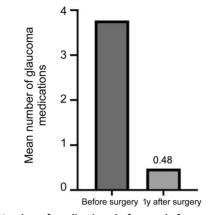

Figure 3 Number of medications before and after surgery.

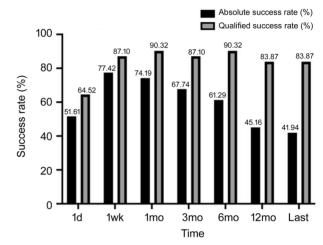

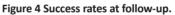

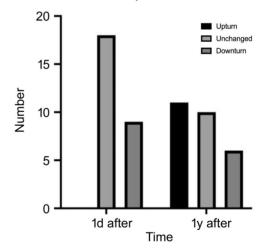



Table 4 Changes in the postoperative visual acuity

Time point	Best-corrected visual acuity (logMAR)				
	Mean±SD	t	Р		
Pre	0.66±0.44	-	-		
1d post	0.70±0.26	-2.735	0.026		
1wk post	0.66±0.38	0.000	1.000		
1mo post	0.67±0.32	-0.075	0.942		
3mo post	0.58±0.29	1.000	0.337		
6mo post	0.58±0.28	1.000	0.337		
12mo post	0.58±0.28	1.000	0.337		
Last follow-up	0.58±0.28	1.000	0.337		

SD: Standard deviation.

was 17.17 mm Hg. The mean reduction in IOP was 45.20%, with 45.16% of patients achieving an IOP below 18 mm Hg and a reduction of over 30%. The above criteria were met by 83.87% of patients with the use of IOP-lowering drugs.

Some previous studies have reported the surgical effect of refractory glaucoma. A study reported that in the group treated with trabeculectomy, the IOP decreased to 14.4±6.6 mm Hg, with an average of 1.4±1.4 medications used^[18]. In a multicenter study conducted by Kirwan *et al*^[19], the success rate at 2y</sup>after trabeculectomy for advanced glaucoma was 64%, defined as IOP below 15 mm Hg, with a reduction of over 40%. Tsagkataki *et al*^[20] explored the value of canaloplasty in advanced glaucoma and found a success rate of 60% within 3y, defined as an IOP<16 mm Hg. In our study, the level and magnitude of IOP seem to be less favorable compared to those in the aforementioned studies. This is likely attributed to our patients having a longer disease course and a more advanced stage of the disease at the time of treatment compared to patients in the previous studies. In addition, our target IOP of 18 mm Hg is higher than that in the aforementioned studies, resulting in a reduced need for IOP-lowering drugs compared to that in the previous studies. Another study involving secondary glaucoma reported a postoperative decrease in IOP to 17.1 mm Hg^[21], which aligns with our results.

However, notably, several multicenter large-sample clinical studies have demonstrated successful outcomes with simple trabeculectomy in the treatment of early primary open angle glaucoma. In one such multicenter clinical study, 222 patients newly diagnosed with glaucoma underwent trabeculectomy as their initial treatment, achieving an average IOP of 12.4 mm Hg 2y after surgery^[22]. In another multicenter study, 132 patients with primary open angle glaucoma underwent trabeculectomy and their IOP decreased from 21.1±5.0 to 11.1±4.3 mm Hg (-45.4%; P<0.01) 1y after treatment. The average number of IOP lowering drugs used was 0.3 ± 0.9 (baseline: 3.0 ± 0.9 ; P < 0.01), with a success rate of 72.7% and a low IOP incidence rate of 49.6%^[23]. Success, defined as an IOP<15 mm Hg, was achieved in 11 eyes, resulting in a success rate of $31.4\%^{[24]}$. In another study, the complete success rate of trabeculectomy was 37.5%^[25]. Therefore, for patients with early to mid-stage glaucoma, it is possible to achieve the target therapeutic effect by either performing trabeculectomy alone or opting for microcatheter-assisted 360-degree trabeculotomy without the need for combined surgery. The patient should be thoroughly and objectively examined and evaluated before formulating the surgical plan.

Our study also included 10 children with congenital glaucoma, of whom three cases received one local IOP-lowering medication at the 3rd month post-surgery. After the administration of the medication, the IOP remained within the target range, while

the other seven children did not require any medication to achieve the target IOP. The 360-degree trabeculotomy assisted by illuminated microcatheters was initially used for the treatment of congenital glaucoma due to the theory of "Barkan membrane". These factors affect aqueous humor drainage, necessitating surgical incision of the diseased trabecular meshwork to address the drainage issue^[26]. The treatment of childhood glaucoma has always posed significant challenges. The earlist angle incision and external trabeculotomy cannot cut large enough meshwork and carry the risk of creating false passages and damaging surrounding tissues, inadvertently entering the retina or choroid during surgery^[27-29]. Microcatheter-assisted 360-degree trabeculotomy enables the visualization of the microcatheter's movement in the Schlemm's canal, allowing for safe and complete incision of the trabecular meshwork and reducing intraoperative complications^[30]. Some studies confirmed that microcatheterassisted trabeculotomy combined with trabeculectomy for primary congenital glaucoma can achieve positive therapeutic effects in the treatment of primary infantile glaucoma^[31-32]. Our study did not achieve such good efficacy, perhaps this difference can be attributed to the higher baseline IOP (31.33±9.24 mm Hg). Considering that the necessity for pediatric patients to undergo examinations and surgeries under general anesthesia, they can neither express themselves autonomously nor be checked frequently, we recommend routine combined trabeculotomy and trabeculectomy surgery for pediatric patients with glaucoma.

In this study, we also included some cases of secondary open angle glaucoma, including one case of pigmentary glaucoma, one case of Posner-Schlossman syndrome, and one case of Axenfeld-Rieger syndrome. Previous studies have applied 360-degree suture trabeculotomy to secondary open angle glaucoma, including uveitic glaucoma, Posner-Schlossman syndrome, pigmentary glaucoma, exfoliation syndrome, trauma, glucocorticoid-induced glaucoma, and almost all types of glaucoma with open angles. These studies achieved the same 1-year success rate as that for primary open angle glaucoma (secondary open angle glaucoma, 89%; primary open angle glaucoma, 84%), and all of them had success rates superior to traditional trabeculotomy surgery (approximately 50%)^[33-34]. Additionally, if a patient with angle-closure glaucoma has an open and non-adhesive closure of the angle, a 360-degree trabeculotomy is also suitable^[35]. In our study, two cases of primary angle-closure glaucoma were treated with phacoemulsification combined with goniosynechialysis, and preoperative angle endoscopy showed an open state. Therefore, this surgical approach was also adopted and was successful.

This study confirms that the most common complication after 360-degree trabeculotomy combined with trabeculectomy

is anterior chamber hemorrhage. The incidence of varying degrees of anterior chamber hemorrhage on the first day after surgery was 86.21%, and the incidence of postoperative high IOP caused by anterior chamber hemorrhage was 34.48%. This finding is similar to that observed in 90% of the reported 360-degree trabeculotomy but significantly higher than the traditional trabeculotomy, as the former involves a relatively large range of trabecular meshwork *via* a circular incision^[30,36]. However, in our study, the resolution of anterior chamber hemorrhage and high IOP was fast owing to the filtering bleb of trabeculectomy, which accelerated the elimination and dilution of blood. It is also possible to adjust the scleral flap suture and filter excess aqueous humor according to the postoperative IOP situation. In this study, there were also five cases (17.24%) with strong filtering and a shallow anterior chamber. However, the incidence was not as high as that reported in the literature (49.6%) after simple trabeculectomy^[23]. Additionally, there were no serious complications, such as low IOP macular degeneration and choroidal detachment, which were relieved after compression bandaging and enhanced mydriasis. This may be attributed to the surgical procedures, use of adjustable sutures, and small amount of anterior chamber bleeding during surgery that reduced the permeability of the filter bleb. Although the proportion of anterior chamber bleeding in the combined group was significantly higher than that in the simple trabeculectomy group (4 cases, 1.80%). However, no other previously reported complications, including dry eye syndrome, blepharitis, meibomian inflammation, conjunctivitis, itchy eyes, tearing, retinal vascular occlusion, and vitreomacular traction, occurred^[22].

Glaucoma is an irreversible eye disease that can lead to blindness, and glaucoma surgery aims to reduce IOP without significantly damaging visual function. However, in our study, it was noted that both early and long-term postoperative patients experienced visual impairment. On the first day after surgery, nine patients experienced visual impairment, which was related to postoperative anterior chamber bleeding, strong filtering, and low IOP. However, at the last follow-up after surgery, six patients still had visual impairment. This may be attributed to the fact that all our patients had refractory late-stage glaucoma, and some may experience unexplained and irreversible central vision loss during trabeculectomy, known as "wipe out"^[37]. Two prospective studies specifically exploring the development of "wipe out"[38-39] did not find severe, irreversible, and unexplained cases of central vision loss, indicating that, if it exists, it may be a rare event. Patients with improved vision starting from 1wk after surgery may experience corneal edema due to a preoperative increase in IOP, while a postoperative decrease in IOP improves the blood supply to the optic nerve. However, these patients with improved vision only had slight relief, such as improvement from light perception to hand movement or counting fingers.

Our study has some limitations. First of all, it's a small sample size retrospective study with a lack of long-term follow-up beyond 1y. Further follow-ups with these patients will help us to know the long-term efficacy of this procedure. Additionally, we studied the refractory glaucoma of children and adults together. In the future, glaucoma in adults or children will be studied separately when we include more cases. Moreover, we did not set up control groups. Whether the combined trabeculotomy reduces the filtration volume of the filtration bleb and hinders its long-term maintenance or not is not easy to measure. In the future, we plan to use advanced imaging detection methods, such as anterior segment optical coherence tomography, which has been developed in recent years, to quantitatively observe the internal structure of filtering blebs and the trabecular meshwork status of the angle. Large-sample prospective studies should be conducted to compare the efficacy and safety of trabeculectomy, microcatheter-assisted 360-degree ab-externo trabeculotomy, or a combination of both.

ACKNOWLEDGEMENTS

We would like to thank Editage (www.editage.com) for English language editing.

Authors' contributions: Qin JY, data curation, investigation, writing-original draft; Liu Y, project administration, supervision; Wang T, conceptualization, writing-review & editing.

Conflicts of Interest: Qin JY, None; Liu Y, None; Wang T, None.

REFERENCES

- Schuster AK, Erb C, Hoffmann EM, Dietlein T, Pfeiffer N. The diagnosis and treatment of glaucoma. *Dtsch Arztebl Int* 2020;117(13):225-234.
- 2 Lee RMH, Bouremel Y, Eames I, Brocchini S, Khaw PT. Translating minimally invasive glaucoma surgery devices. *Clin Transl Sci* 2020;13(1):14-25.
- 3 Valenzuela F, Oportus MJ, Pérez CI, et al. Ahmed glaucoma drainage implant surgery in the management of refractory uveitic glaucoma: long-term follow up. Arch Soc Esp Oftalmol 2018;93(9):431-438.
- 4 Maier PC, Funk J, Schwarzer G, Antes G, Falck-Ytter YT. Treatment of ocular hypertension and open angle glaucoma: meta-analysis of randomised controlled trials. *BMJ* 2005;331(7509):134.
- 5 Garway-Heath DF, Crabb DP, Bunce C, et al. Latanoprost for open angle glaucoma (UKGTS): a randomised, multicentre, placebocontrolled trial. *Lancet* 2015;385(9975):1295-1304.
- 6 Sun ZH, Li SS, Wang W, Zhang MM, Liu W, Ji Z, Wang JR, Sun Y, Liu MK, Liu CJ. Treatment of filtration bleb dysfunction after glaucoma surgery by needle revision of filtration bleb combined with conbercept. *Medicine* 2023;102(34):e34591.

Int J Ophthalmol, Vol. 18, No. 1, Jan. 18, 2025 www.ijo.cn Tel: 8629-82245172 8629-82210956 Email: ijopress@163.com

- 7 Stallworth JY, O'Brien KS, Han Y, Oatts JT. Efficacy of Ahmed and baerveldt glaucoma drainage device implantation in the pediatric population: a systematic review and meta-analysis. *Surv Ophthalmol* 2023;68(4):578-590.
- 8 Smith BL, Ellyson AC, Kim WI. Trabectome-initiated gonioscopy-assisted transluminal trabeculotomy. *Mil Med* 2018; 183(suppl_1):146-149.
- 9 Vinod K, Gedde SJ, Feuer WJ, Panarelli JF, Chang TC, Chen PP, Parrish RK 2nd. Practice preferences for glaucoma surgery: a survey of the American glaucoma society. *J Glaucoma* 2017;26(8):687-693.
- 10 Harris JM, Solá-Del Valle D. Effective treatment of a normaltension glaucoma patient with bilateral ab externo XEN Gel Stent implantation. *Am J Ophthalmol Case Rep* 2020;20:100947.
- 11 Richter GM, Coleman AL. Minimally invasive glaucoma surgery: current status and future prospects. *Clin Ophthalmol* 2016;10:189-206.
- 12 Wu TY, Cui C, Li YT, Hong Y, Zhang C. Outcome of illuminated microcatheter-assisted circumferential trabeculotomy following failed angle surgery in PAX6 aniridic glaucoma: a case report and literature review. *BMC Ophthalmol* 2024;24(1):157.
- 13 Papadopoulos M, Khaw PT. Advances in the management of paediatric glaucoma. *Eye (Lond)* 2007;21(10):1319-1325.
- 14 Johnson DH, Johnson M. How does nonpenetrating glaucoma surgery work? Aqueous outflow resistance and glaucoma surgery. *J Glaucoma* 2001;10(1):55-67.
- 15 Rosenquist R, Epstein D, Melamed S, Johnson M, Grant WM. Outflow resistance of enucleated human eyes at two different perfusion pressures and different extents of trabeculotomy. *Curr Eye Res* 1989;8(12):1233-1240.
- 16 Sarkisian SR, Mathews B, Ding K, Patel A, Nicek Z. 360° ab-interno trabeculotomy in refractory primary open angle glaucoma. *Clin Ophthalmol* 2019;13:161-168.
- 17 The advanced glaucoma intervention study (AGIS): 7. the relationship between control of intraocular pressure and visual field deterioration. The AGIS investigators. *Am J Ophthalmol* 2000;130(4):429-440.
- 18 Saheb H, Gedde SJ, Schiffman JC, Feuer WJ, Tube Versus Trabeculectomy Study Group. Outcomes of glaucoma reoperations in the tube versus trabeculectomy (TVT) study. Am J Ophthalmol 2014;157(6):1179-1189.e2.
- 19 Kirwan JF, Lockwood AJ, Shah P, *et al.* Trabeculectomy in the 21st century A multicenter analysis. *Ophthalmology* 2013;120(12): 2532-2539.
- 20 Tsagkataki M, Bampouras TM, Choudhary A. Outcomes of viscocanalostomy and phaco-viscocanalostomy in patients with advanced glaucoma. *Graefes Clin Exp Ophthalmol* 2018;256(8): 1481-1487.
- 21 Zetterberg M, Nyström A, Kalaboukhova L, Magnusson G. Outcome of surgical treatment of primary and secondary glaucoma in young children. *Acta Ophthalmol* 2015;93(3):269-275.
- 22 King AJ, Hudson J, Fernie G, et al, TAGS Study Group. Primary

trabeculectomy for advanced glaucoma: pragmatic multicentre randomised controlled trial (TAGS). *BMJ* 2021;373:n1014.

- 23 Baker ND, Barnebey HS, Moster MR, et al. Ab-externo MicroShunt versus trabeculectomy in primary open angle glaucoma one-year results from a 2-year randomized, multicenter study. Ophthalmology 2021;128(12):1710-1721.
- 24 Dada T, Sharma A, Midha N, Angmo DW, Gupta S, Sihota R. Efficacy of trabeculectomy combined with limited deep sclerectomy versus trabeculectomy alone: a randomized-controlled trial. *J Glaucoma* 2021;30(12):1065-1073.
- 25 Rolim-de-Moura C, Esporcatte BLB, F Netto C, Paranhos A Jr. Baerveldt implant versus trabeculectomy as the first filtering surgery for uncontrolled primary congenital glaucoma: a randomized clinical trial. *Arq Bras Oftalmol* 2020;83(3):215-224.
- 26 Chang I, Caprioli J, Ou Y. Surgical management of pediatric glaucoma. Dev Ophthalmol 2017;59:165-178.
- 27 Celea C, Dragosloveanu S, Pop M, Celea C. Comparison of 360-degree circumferential trabeculotomy and conventional trabeculotomy in primary pediatric glaucoma surgery: part 1. J Pediatr Ophthalmol Strabismus 2016;53(6):357-364.
- 28 Shi Y, Wang HZ, Yin J, Li M, Zhang XF, Xin C, Chen XY, Wang NL. Microcatheter-assisted trabeculotomy versus rigid probe trabeculotomy in childhood glaucoma. *Br J Ophthalmol* 2016;100(9):1257-1262.
- 29 Khalil DH, Abdelhakim MA. Primary trabeculotomy compared to combined trabeculectomy-trabeculotomy in congenital glaucoma: 3-year study. *Acta Ophthalmol* 2016;94(7):e550-e554.
- 30 Jamerson EC, Solyman O, Yacoub MS, Abushanab MMI, Elhusseiny AM. Angle surgery in pediatric glaucoma following cataract surgery. *Vision (Basel)* 2021;5(1):9.
- 31 Khairy MA, Kenawy S, Fawzi KM, Al-Nashar HY. Combined trabeculotomy-trabeculectomy with and without augmentation in primary congenital glaucoma: triple-armed randomized controlled trial. *Int Ophthalmol* 2023;43(5):1591-1600.
- 32 Shakrawal J, Bali S, Sidhu T, Verma S, Sihota R, Dada T. Randomized trial on illuminated-microcatheter circumferential trabeculotomy versus conventional trabeculotomy in congenital glaucoma. Am J Ophthalmol 2017;180:158-164.
- 33 Chin S, Nitta T, Shinmei Y, Aoyagi M, Nitta A, Ohno S, Ishida S, Yoshida K. Reduction of intraocular pressure using a modified 360-degree suture trabeculotomy technique in primary and secondary open angle glaucoma. *J Glaucoma* 2012;21(6):401-407.
- 34 Aktas Z, Ucgul AY, Bektas C, Sahin Karamert S. Surgical outcomes of prolene gonioscopy-assisted transluminal trabeculotomy in patients with moderate to advanced open angle glaucoma. J Glaucoma 2019;28(10):884-888.
- 35 Sharkawi E, Artes PH, Lindegger DJ, Dari ML, El Wardani M, Pasquier J, Guarnieri A. Gonioscopy-assisted transluminal trabeculotomy in primary angle-closure glaucoma. *Graefes Arch Clin Exp Ophthalmol* 2021;259(10):3019-3026.

Microcatheter-assisted 360-degree trabeculotomy combined with trabeculectomy

- 36 Sarkisian SR Jr. An illuminated microcatheter for 360-degree trabeculotomy [corrected] in congenital glaucoma: a retrospective case series. J AAPOS 2010;14(5):412-416.
- 37 Moster MR, Moster ML. Wipe-out: a complication of glaucoma surgery or just a blast from the past? *Am J Ophthalmol* 2005;140(4): 705-706.
- 38 Balekudaru S, George R, Panday M, Singh M, Neog A, Lingam V. Prospective evaluation of early visual loss following glaucoma-filtering surgery in eyes with split fixation. *J Glaucoma* 2014;23(4):211-218.
- 39 Hu T, Xu LJ, Chen XH, Liu BB, Zhang H. Visual acuity and visual field changes in patients with end-stage PACG with tubular visual field after cataract surgery. *Ophthalmic Res* 2023;66(1):620-626.