Basic Research 

# Identification of a novel FOXL2 mutation in a fourthgeneration Chinese family with blepharophimosis-ptosisepicanthus inversus syndrome

Wei-Ning Rong, Mei-Jiao Ma, Wei Yang, Shi-Qin Yuan, Xun-Lun Sheng

Department of Ophthalmology, Ningxia Eye Hospital, People's Hospital of Ningxia Hui Autonomous Region (First Affiliated Hospital of Northwest University for Nationalities), Yinchuan 750002, the Ningxia Hui Autonomous Region, China

Co-first authors: Wei-Ning Rong and Mei-Jiao Ma

**Correspondence to:** Xun-Lun Sheng. Department of Ophthalmology, Ningxia Eye Hospital, People's Hospital of Ningxia Hui Autonomous Region, Huanghe Road, Jinfeng District, Yinchuan 750002, the Ningxia Hui Autonomous Region, China. shengxunlun@163.com

Received: 2020-11-01 Accepted: 2021-01-29

# Abstract

• AIM: To characterize the genetic causes and clinical features in a four-generation Chinese family with blepharophimosisptosis-epicanthus inversus syndrome (BPES).

• **METHODS:** Thirteen patients with BPES and eight healthy family members were included in this study. All participants received routine ophthalmic examinations. The target next-generation sequencing (NGS) was performed to determine the causative mutation for this family. The silico analysis was also applied to predict the pathogenesis of identified mutations.

• **RESULTS:** All patients had severe ptosis, normal intelligence, female patients have normal fertility. Genetic assessments revealed a heterozygous insertion variation in FOXL2 gene, c.672\_701insGCGGCTGCCGC CGCAGCTGCTG CAGGCGCT (p.Ala234\_Gly235linsAAAAAAAAAA), carried by 13 patient but absent in all unaffected members. In silico analysis supported the pathogenic nature of this highly conserved variant. This mutation resulted in the insertion of 10 amino acids into the encoded polyala nine chain, which increased the number of original polyalanine chains from 14 to 24, resulting in an extended protein.

• **CONCLUSION:** A novel FOXL2 mutation c.672\_701ins GCGGCTGCCGCCGCAGCTGCTGC AGGCGCT (p.Ala234\_ Gly235linsAAAAAAAAAA) was identified in a large Chinese family with BPES. This study amplified the genotypic spectrum of FOXL2-BPES and better illustrates its genotype-phenotype correlations, which provided a basis for elucidating the pathogenesis of BPES and genetic counseling.

• **KEYWORDS:** blepharophimosis-ptosis-epicanthus inversus syndrome; FOXL2; mutation; Chinese

# DOI:10.18240/ijo.2021.04.04

**Citation:** Rong WN, Ma MJ, Yang W, Yuan SQ, Sheng XL. Identification of a novel FOXL2 mutation in a fourth-generation Chinese family with blepharophimosis ptosis epicanthus inversus syndrome. *Int J Ophthalmol* 2021;14(4):504-509

### INTRODUCTION

**B** lepharophimosis-ptosis-epicanthus inversus syndrome (BPES; OMIM# 110100) is an autosomal dominant developmental disorder with the prevalence of approximately 1 in 50 000<sup>[1]</sup>. It has been reported there were no prevalence differences in gender, race, or ethnicity<sup>[2]</sup>. The clinical features of BPES include complex eyelid/ocular deformities characterized by blepharophimosis, ptosis, epicanthus inversus and telecanthus. BPES has been divided into two types based on the presence or absence of premature ovarian failure (POF). Type I is characterized by eyelid malformation and female infertility due to POF, and type II is characterized only by eyelid malformation<sup>[1]</sup>.

Up to now, six pathogenic genes (FOXL2, CRBP, INHBA, EGFR, HOX1, BPESC1) have been found to be associated with BPES and the majority (88%) of patients with BPES harbor pathogenic mutations in the FOXL2 gene<sup>[3]</sup>. FOXL2 gene is 2.7 kb and located on chromosome 3q22.3 with one exon, which encodes 376 amino acids. The FOXL2 protein contains a 110-amino-acid DNA-binding forkhead domain (residues 54-164) and a polyalanine (poly-Ala) tract of 14 residues of unknown function (residues 221-234)<sup>[4]</sup>.

FOXL2 is an important factor in embryonic development of the eyelids and ovaries, as well as in the growth of the female gonads<sup>[5]</sup>. To date, more than 200 mutations on the FOXL2 gene have been reported in patients with BPES<sup>[6]</sup>. Most of the genetic defects found in BPES were caused by genetic mutations, and others were caused by genomic rearrangements involving the FOXL2 gene<sup>[7]</sup>. Although there are some

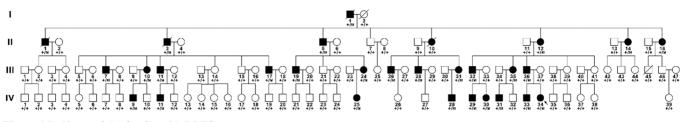

Figure 1 Pedigree of the family with BPES.

studies have suggested that different mutations in FOXL2 were associated with BPES types, direct genotype-phenotype association remains to be further confirmed due to the lack of de novo genetic study and the clinical heterogeneity of BPES patients<sup>[8]</sup>. Therefore, identifying novel FOXL2 mutations and further investigating their contributions to the pathogenesis of BPES will provide biomarkers for early detection of BPES and potential implications for therapeutic intervention.

In the present study, we identified a novel mutation of the FOXL2 gene from a large Chinese family displaying typical type II BPES phenotypes.

#### SUBJECTS AND METHODS

**Ethical Approval** This research conformed to the Declaration of Helsinki and was prospectively reviewed and approved by the Ethics Committee of Ningxia Eye Hospital. All participants gave written informed consent prior to enrolment.

Patients A non-consanguineous Chinese pedigree with BPES members (Figure 1) was recruited from the Ningxia Eye Hospital. Twenty-one members of this family were recruited in this study, including 13 patients and 8 unaffected family members. Medical records of each participant were reviewed. Routine ophthalmic examinations were performed on all participants, including uncorrected visual acuities, best corrected visual acuities (BCVAs), slit-lamp examination, fundus examination, color face photography. The length and height of the eyelid fissure, the distance between inner canthus, the muscle strength of levator eyelid and the muscle strength of frontal muscle were measured. The diagnostic criteria of BPES included blepharophimosis, ptosis, epicanthus inversus and telecanthus. We extracted DNA samples from these 21 members. In addition, to determine the type of BPES, the reproductive function the female patients were examined especially. The proband (IV-34) in this family was a 10-yearold girl who presented with the typical features of BPES, including small palpebral fissure, ptosis, epicanthus inversus and telecanthus.

**Targeted NGS Approach and in Silico Analysis** Samples of peripheral venous blood (5 mL) were collected from each participant for genomic DNA extraction using a QIAmp DNA Mini Blood Kit (Qiagen, Hilden, Germany). To reveal the pathogenic mutation in this family, targeted NGS approach was selectively performed on the proband (IV-34), patient (III-32) and

normal family member (IV-32). The target sequence capture chip including the reported 403 eye anterior segment disease genes, according to known disease genes and mutations, customize specific oligonucleotides nucleoside acid probe, nucleic acid sequence data reference to Ensembl database (https://www.ensembl.org) and UCSC website CCDS database (https://genome.ucsc.edu). The target genomic region was captured in liquid phase by Agilent SureSelect exon targeting sequence enrichment system of Applied BioSystems (ABI, USA). Library preparation, qualification, and NGS were further performed on the Illumina Hiseq2000 platform (Illumina, Inc., San Diego, CA, USA). After sequencing, the raw data were saved as a FASTO format, then followed the bioinformatics analysis, then the data would be transformed to VCF format, variants were further annotated by ANNOVAR (http://annovar. openbioinformatics.org/en/latest/) and associated with multiple databases, such as 1000 genome (http://www.1000genomes. or/), dbSNP (http://www.ncbi.nlm.nih.gov/projects/SNP/), HGMD (http://www.biobase-international. com/product/ hgmd), and confirmed associated pathogenic gene mutational site by PCR and Sanger sequencing. The sequences were verified by comparing them to the human genomic sequence of FOXL2 (GenBank NG 012454.1) and screened for mutations.

In Silico Analysis The possible effects of the amino acid changes on the function of FOXL2 protein was predicted by using the PolyPhen-2 (http://genetics.bwh.harvard.edu/ pph2/), the Sorting Tolerant from Intolerant (SIFT) algorithm (http://sift.jcvi.org/www/SIFT enst submit.html), and the Mutation Taster (http://www.mutationtaster.org/). The predicted score of polyphen2 (HDIV/HVAR) is close to 1, indicating that it is probably damaging (D), otherwise it is possibly damaging (P) or benign (B). Analyzed by Sift, amino acids with probabilities <0.05 are predicted to be deleterious (D). The scores of Mutation Taster analysis are between 0 and 1, it is more likely to be disease causing with the score closer to 1. Sanger sequencing was performed for intrafamilial cosegregation analysis. The allele frequencies of the mutations in the normal population were viewed in 1000 Genome (http://browser.1000genomes.org/index.html), EVS (http://evs.gs.washington.edu/EVS/) and EXAC (http://exac. broadinstitute.org/) databases.

A novel FOXL2 mutation in	blepharophimosis	ptosis epicanthus i	inversus syndrome
---------------------------	------------------	---------------------	-------------------

No.	Sex	Patients/Normal	The function of levator muscle of upper eyelid (mm)		The function of frontal muscle (mm)		Length of palpebral fissure (mm)		Height of palpebral fissure (mm)		Inner canthic diameter
			OD	OS	OD	OS	OD	OS	OD	OS	(mm)
II-11	М	Ν	10	10	4	4	23	23	7	7	46
II-12	F	Р	0	0	2	5	20	20	2.5	2.5	46
III-7	М	Р	0	0	13	9	17	13	1.5	1	41
III-9	М	Ν	10	11	9	6	26	27	6	7	31
III-10	F	Р	0	0	8	10	21	24	1	1	39
III-12	F	Ν	11	11	7	6	29	27	7	5	38
III-14	F	Ν	11	12	5	4	27	27	8	8	34
III-32	М	Р	0	0	11	7	24	25	2	2.5	44
III-33	F	Ν	11	12	11	12	30	30	10	11	45
III-34	М	Ν	7	7	8	8	24	25	5	5	30
III-35	F	Р	1	0	4	6	20	15	2	1.5	45
III-36	М	Р	0	0	13	9	17	13	1.5	1	41
III-37	F	Ν	11	14	11	9	29	29	11	12	41
IV-9	М	Р	2	2	4	4	28	25	6	5.5	41.5
IV-11	М	Р	0	0	9	10	26	25	2	2.5	41
IV-29	М	Р	0	0	9	10	26	25	2	1	41
IV-30	F	Р	0	0	10	10	21	22	1	1	43
IV-31	М	Р	0	0	13	12	28	26	2.5	2.5	41
IV-32	М	Ν	12	12	11	12	27	28	8	8	33
IV-33	М	Р	0	1	8	10	22	24	1	1	44
IV-34	F	Р	0	0	9	10	24	24	1	1	40

#### Table 1 Clinical features of the pedigree

**Conservational Analysis** UNIPROT knowledgebase (https://www.uniprot.org), a central hub for the collection of functional information on proteins, with accurate, consistent and rich annotation, was used to obtain amino acid sequence of FOXL2 from different species, and then they were aligned and analyzed by alignment tool-Multalin (http://sacs.ucsf.edu/cgi-bin/multalin.py). Low change of the amino acid site we focused between these sequences indicates that it is highly conserved among species and the mutation occurring at this site is more likely to affect the structure and function of related protein.

#### RESULTS

**Clinical Features** We collected a four-generation, 104-member Chinese family with 29 individuals suffering from BPES, as shown in Figure 1. The pattern of inheritance in this family is autosomal dominant. A total of 13 BPES patients and 8 normal family members were included in our study. All patients in this family demonstrated the typical features of BPES, including small palpebral fissures, ptosis, telecanthus and epicanthus inversus. Some patients had signs of mandible lifting and head backward (Table 1). None of the patients showed microcephaly, intellectual disability or other malformations. All adult female patients had offspring (Figure 1).

The proband IV-34, a 10-year-old girl, the visual acuity was 10/20 in both eyes with a mild hyperopia. The clinical

features include a flattened bridge of the nose, wide inner canthus spacing in both eyes, inverted inner canthus covering the lacrimal montanus, ptosis of the upper eyelid, and upper eyelid occlusion of the upper 2/3 pupil. The length of palpebral fissure is 24mm and the height of palpebral fissure is 3mm of both eyes, the inner canthic diameter is 42mm (40-44mm). The function of levator muscle of upper eyelid of both eyes is 0 and the function of frontal muscle of both eyes is 9 mm. Both her father and brother were diagnosed with BPES, and her mother was normal (Figure 2).

According to clinical manifestations, this family was diagnosed BPES type II. Amblyopia was found in 8 patients (16 eyes), 7 with hyperopia, 2 with myopia, and 12 with astigmatism.

**Mutation Analysis** Using the panel sequencing we initially identified a novel heterozygous insertion mutation c.672\_701ins GCGGCTGCCGCCGCAGCTGCTGCAGGCG CT (p.Ala234\_Gly235linsAAAAAAAAAA) (Figure 3) of FOXL2 gene in the proband IV-34 and III-32 and then segregated the disease status, finally confirmed in other eleven patients and absence in the unaffected members respectively by sanger sequencing (Figure 3). The heterozygous insert mutation has not been previously reported in the literature and was also not detected in the normal people database of gene sequencing company (Agilent Technologies, Inc.). The mutation was not found in ESP database, 1000 database

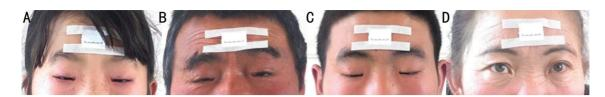

Figure 2 Photos of eye appearance in the BPES pedigree A: The proband; B: Proband's father; C: Proband's brother; D: Proband's mother.

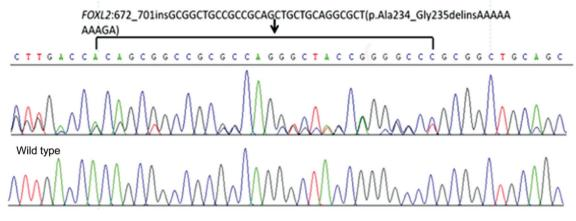

**Figure 3 Sequence analysis** A heterozygous insertion mutation c.672\_701ins GCGGCTGCCGCCGCAGCTGCTGCAGGCGCT (p.Ala234\_Gly235linsAAAAAAAAA) of FOXL2 gene were identified in the affected individuals.

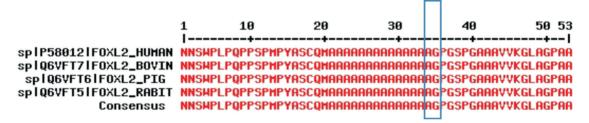

Figure 4 Conservation analysis Orthologous protein sequence alignment of FOXL2 from humans, bovine, pig (*S. scrofa*), and rabbit. The mutated residue 234-235 showed highly conserved among species.

and EXAC database (that is, the mutation frequency of this mutation in normal population was 0). This mutation resulted in the insertion of 10 amino acids into the encoded polyalanine chain, which increased the number of original polyalanine chains from 14 to 24, resulting in an extended protein.

Furthermore, in silico analysis by the prediction programs for variant of c.672\_701ins GCGGCTGCCGCCGCAGCTGCT GCAGGCGCT, mutation taster obtained prediction score of 1 and indicated disease causing. This amino acid change was probably damaging predicted by PolyPhen-2 (score=1.000) and SIFT (score=0.00) programs.

In this Chinese BPES family, the heterozygous insertion mutation c.672\_701ins GCGGCTGCCGCCGCAGCTG CTGCAGGCGCT (p.Ala234\_Gly235linsAAAAAAAAAA were identified and protein function predicted. In this mutation, the alanine at position 234 was highly conserved among different species by proteomic conservation analysis (Figure 4). In general, this pathogenic variant is likely to be the causative mutation for the disease phenotype in this family. The segregation of the p.Ala234\_Gly235linsAAAAAAAAAA mutation within the family was verified because it was only present in all affected individuals but not present in other normal family members. The population frequency analysis showed this mutation in normal population was 0. There are no other potential pathogenic variants detected in this study. The well-established correlations between the genes mutated and the disease phenotypes for this family.

#### DISCUSSION

BPES is an autosomal dominant disorder caused by monoallelic mutations of the FOXL2 gene<sup>[9]</sup>. In this study, we reported a novel heterozygous insertion mutation c.672\_701ins GCGGCTGCCGCCGCAGCTGCTGCAGGCGCT (p.Ala234\_Gly235linsAAAAAAAAAA) in the FOXL2 gene in a BPES pedigree.

In our study, the clinical diagnosis was BPES type II. As previously reported, genetic defects involving the FOXL2 gene can be identified in nearly 90% of BPES patients<sup>[10]</sup>. The mutations included missense mutations, premature stop codons, expansions of the region encoding the poly-Ala tract and frameshift mutations leading to a shorter or longer protein<sup>[11]</sup>. However, the correlation between BPES types and mutation type remains to be further defined. Poly-Ala expansion mutations usually lead to BPES type II, whereas truncations before the poly-Ala tract often led to BPES type I<sup>[12-13]</sup>. The heterozygous insertion mutation detected of our research also verified the relationship between the genotype and phenotype.

FOXL2 mutations have been classified according to their predicted function of the protein. The mutations that cause truncated proteins can be classified into four categories: protein without forkhead domain (A); protein with a partial forkhead domain (B); protein with complete forkhead domain, but without poly-Ala tract (C); and predicted frameshift variants that lead to truncated proteins with complete forkhead (D) and poly-Ala domains. In addition, group E includes mutations causing elongation of FOXL2 protein, group F includes in-frame changes, group G are missense mutations, and group H comprises chromosomal rearrangements disrupting FOXL2<sup>[14-15]</sup>. Thus, in our study, the insertion mutation c.672 701ins GCGGCTGCCGCCGCAGCTGCTGCAGGCGCT (p.Ala234 Gly235linsAAAAAAAAAA was classified to group E.

Two FOXL2 hotspots have been identified in BPES subjects. One of them is located at the polyproline tract domain (amino acids 283 a 288), accounting for 13% of all described intragenic mutations. The other FOXL2 hot spot is located at the polyalanine tract and is associated with about 30% of all pathogenic FOXL2 changes<sup>[14]</sup>. The mutation of our study was located at this region and was predicted to extend the tract of alanine. Poly-Ala expansions cause aggregation, mislocutions, and intranuclear mobility of the protein<sup>[16]</sup>. These suggest that the novel mutation c.672\_701ins GCGGCT GCCGCAGCTGCTGCAGGCGCT (p.Ala234\_Gly235 linsAAAAAAAAAAAAAA) in the FOXL2 gene may be pathogenic and thus responsible for the pathogenesis of BPES patients.

It has been reported that the variation of different base changes c.672\_701dupGCGGCTGCAGCCGCAGCTGCAGC CGCT (p.Ala234\_Gly235insAAAAAAAAA) at the same position as the mutation in this study at the same position was detected in patients with a number of BPES patients<sup>[17-19]</sup>. About 30% of the patients caused by this duplicate mutation related to type II BPES, but rarely reported in the Asian people. In this study, the insertion mutation of this locus was reported for the first time, which again proved that this region was the hot spot of BPES mutation.

Due to congenital ptosis, inverted inner canthus and narrow eyelid fissure at birth, patients with BPES are disturbed, inhibited and deprived of visual stimulation during the critical period of visual development, which eventually leads to visual development disorders and amblyopia. Early diagnosis and treatment of congenital ptosis will help to prevent and manage these eye abnormalities. We examined the refractive status of 8 patients from this family after excluding other eye diseases. Among them, 2 adults presented severe amblyopia without surgical treatment, and 2 adults showed moderate amblyopia after surgical treatment 10 years ago. The remaining 4 patients were aged between 10 and 19 years old, accompanied by varying degrees of ametropia and amblyopia. They were currently undergoing a one-stage surgical treatment (epicanthus correction and eyelid fissure enlargement). This finding also confirmed that patients with BPES can have amblyopia and ametropia at the same time. However, due to the small number of cases, a detailed description of the visual function of patients with BPES could not be made. Since BPES has a serious impact on the visual function of children, early diagnosis and treatment of congenital ptosis will help to prevent and manage these eye abnormalities.

In conclusion, we identified a novel FOXL2 insertion mutation c.672\_701ins GCGGCTGCCGCCGCAGCTGCTGCA GGCGCT (p.Ala234\_Gly235linsAAAAAAAAAA) in a Chinese family with BPES type II. The mutation was located at the polyalanine tract and first reported in the Asian people. The phenotypes of the pedigree included small palpebral fissures, ptosis, telecanthus and epicanthus inversus with normal fertility. The present study amplified the genotypic spectrum of FOXL2-BPES and better illustrates its genotype-phenotype correlations, which provided a basis for elucidating the pathogenesis of BPES and genetic counseling.

# ACKNOWLEDGEMENTS

Conflicts of Interest: Rong WN, None; Ma MJ, None; Yang W, None; Yuan SQ, None; Sheng XL, None. REFERENCES

- Bertini V, Valetto A, Baldinotti F, Azzarà A, Cambi F, Toschi B, Giacomina A, Gatti GL, Gana S, Caligo MA, Bertelloni S. Blepharophimosis, ptosis, epicanthus inversus syndrome: new report with a 197-kb deletion upstream of *FOXL2* and review of the literature. *Mol Syndromol* 2019;10(3):147-153.
- 2 Verdin H, De Baere E. Blepharophimosis, ptosis, and epicanthus inversus. Seattle:University of Washington, GeneReviews, 2015:1-18.
- 3 Beysen D, de Paepe A, De Baere E. FOXL2 mutations and genomic rearrangements in BPES. *Hum Mutat* 2009;30(2):158-169.
- 4 Yang XW, He WB, Gong F, Li W, Li XR, Zhong CG, Lu GX, Lin G, Du J, Tan YQ. Novel FOXL2 mutations cause blepharophimosis-ptosisepicanthus inversus syndrome with premature ovarian insufficiency. *Mol Genet Genomic Med* 2018;6(2):261-267.
- 5 Fan JY, Han B, Qiao J, Liu BL, Ji YR, Ge SF, Song HD, Fan XQ. Functional study on a novel missense mutation of the transcription factor FOXL2 causes blepharophimosis-ptosis-epicanthus inversus syndrome (BPES). *Mutagenesis* 2011;26(2):283-289.

- 6 Caburet S, Georges A, L'Hôte D, Todeschini AL, Benayoun BA, Veitia RA. The transcription factor FOXL2:at the crossroads of ovarian physiology and pathology. *Mol Cell Endocrinol* 2012;356(1-2): 55-64.
- 7 Beysen D, De Jaegere S, Amor D, *et al.* Identification of 34 novel and 56 known FOXL2 mutations in patients with Blepharophimosis syndrome. *Hum Mutat* 2008;29(11):E205-E219.
- 8 Zhou L, Wang JQ, Wang TL. Functional study on new FOXL2 mutations found in Chinese patients with blepharophimosis, ptosis, epicanthus inversus syndrome. *BMC Med Genet* 2018;19(1):121.
- 9 Grzechocińska B, Warzecha D, Wypchło M, Ploski R, Wielgoś M. Premature ovarian insufficiency as a variable feature of blepharophimosis, ptosis, and epicanthus inversus syndrome associated with c.223C>T p.(Leu75Phe) FOXL2 mutation: a case report. *BMC Med Genet* 2019;20(1):132.
- 10 Hu JM, Ke HN, Luo W, Yang YJ, Liu HL, Li GY, Qin YY, Ma JL, Zhao SD. A novel FOXL2 mutation in two infertile patients with blepharophimosis-ptosis-epicanthus inversus syndrome. J Assist Reprod Genet 2020;37(1):223-229.
- 11 Bunyan DJ, Thomas NS. Screening of a large cohort of blepharophimosis, ptosis, and epicanthus inversus syndrome patients reveals a very strong paternal inheritance bias and a wide spectrum of novel FOXL2 mutations. *Eur J Med Genet* 2019;62(7):103668.
- 12 Crisponi L, Deiana M, Loi A, Chiappe F, Uda M, Amati P, Bisceglia L, Zelante L, Nagaraja R, Porcu S, Ristaldi MS, Marzella R, Rocchi M, Nicolino M, Lienhardt-Roussie A, Nivelon A, Verloes A, Schlessinger D, Gasparini P, Bonneau D, Cao A, Pilia G. The putative forkhead transcription factor FOXL2 is mutated in blepharophimosis/ptosis/ epicanthus inversus syndrome. *Nat Genet* 2001;27(2):159-166.
- 13 Xue M, Zheng J, Zhou Q, Hejtmancik JF, Wang Y, Li SL. Novel FOXL2 mutations in two Chinese families with blepharophimosisptosis-epicanthus inversus syndrome. *BMC Med Genet* 2015;16:73.

- 14 Chacón-Camacho OF, Salgado-Medina A, Alcaraz-Lares N, López-Moreno D, Barragán-Arévalo T, Nava-Castañeda A, Rodríguez-Uribe G, Lieberman E, Rodríguez-Cabrera L, González-Del Angel A, Borbolla AM, Fernández-Hernández L, Graue-Hernández EO, Zenteno JC. Clinical characterization and identification of five novel FOXL2 pathogenic variants in a cohort of 12 Mexican subjects with the syndrome of blepharophimosis-ptosis-epicanthus inversus. *Gene* 2019;706:62-68.
- 15 De Baere E, Dixon MJ, Small KW, Jabs EW, Leroy BP, Devriendt K, Gillerot Y, Mortier G, Meire F, van Maldergem L, Courtens W, Hjalgrim H, Huang S, Liebaers I, van Regemorter N, Touraine P, Praphanphoj V, Verloes A, Udar N, Yellore V, Chalukya M, Yelchits S, de Paepe A, Kuttenn F, Fellous M, Veitia R, Messiaen L. Spectrum of FOXL2 gene mutations in blepharophimosis-ptosis-epicanthus inversus (BPES) families demonstrates a genotype--phenotype correlation. *Hum Mol Genet* 2001;10(15):1591-1600.
- 16 Elzaiat M, Todeschini AL, Caburet S, Veitia RA. The genetic makeup of ovarian development and function: the focus on the transcription factor FOXL2. *Clin Genet* 2017;91(2):173-182.
- 17 Ramírez-Castro JL, Pineda-Trujillo N, Valencia AV, Muñetón CM, Botero O, Trujillo O, Vásquez G, Mora BE, Durango N, Bedoya G, Ruiz-Linares A. Mutations in FOXL2 underlying BPES (types 1 and 2) in Colombian families. *Am J Med Genet* 2002;113(1):47-51.
- 18 Dollfus H, Stoetzel C, Riehm S, Lahlou Boukoffa W, Bediard Boulaneb F, Quillet R, Abu-Eid M, Speeg-Schatz C, Francfort JJ, Flament J, Veillon F, Perrin-Schmitt F. Sporadic and familial blepharophimosis -ptosis-epicanthus inversus syndrome: FOXL2 mutation screen and MRI study of the superior levator eyelid muscle. *Clin Genet* 2003;63(2):117-120.
- 19 Vincent AL, Watkins WJ, Sloan BH, Shelling AN. Blepharophimosis and bilateral Duane syndrome associated with a FOXL2 mutation. *Clin Genet* 2005;68(6):520-523.